## Epithelioid Pleural Mesothelioma Is Characterized by Tertiary Lymphoid Structures in Long Survivors: Results from the MATCH Study



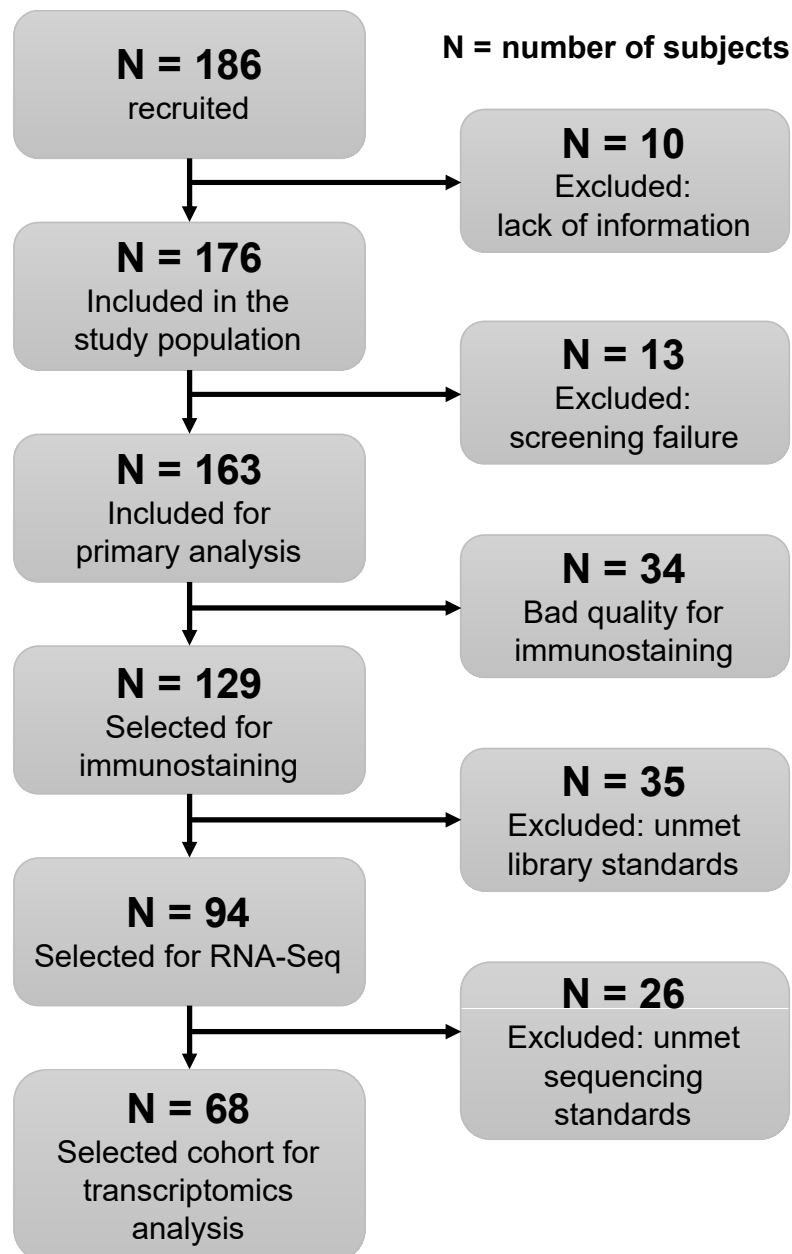

**Figure S1.** Flowchart representing the number of subjects recruited at the beginning of the study and the number of cases removed at each steps of the work.



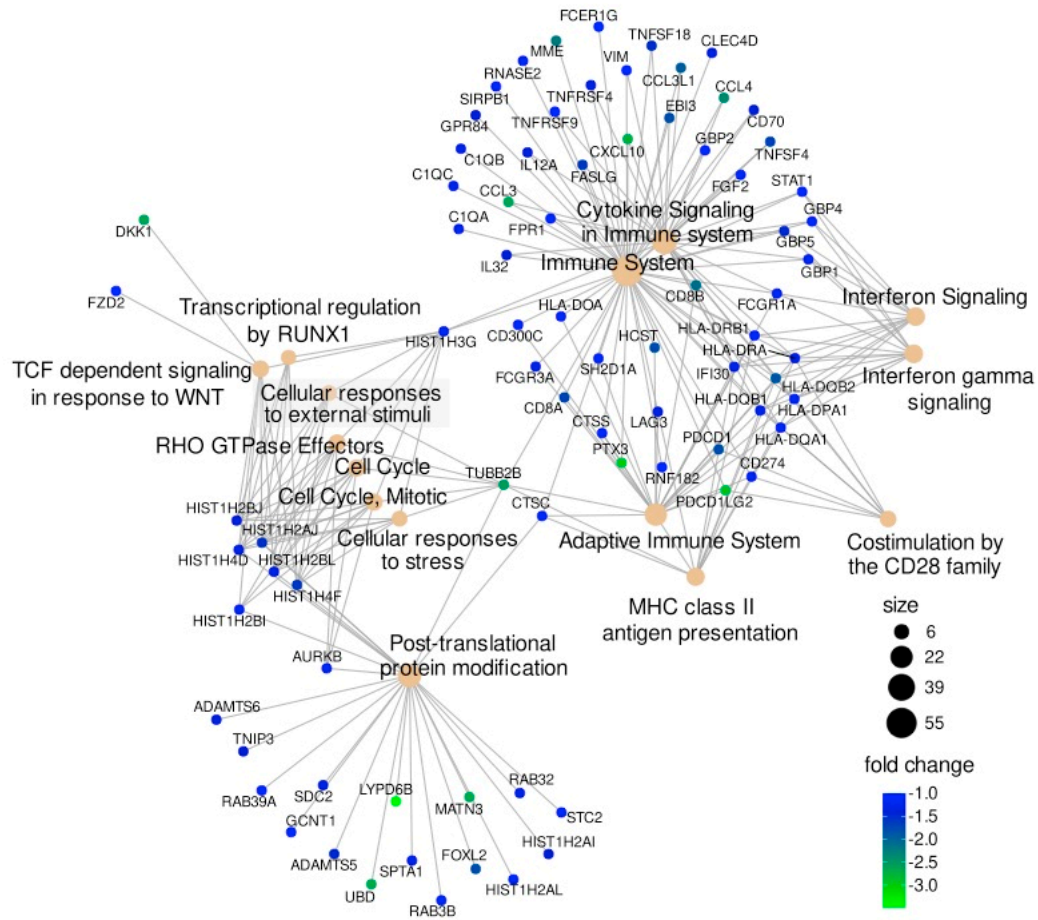

**Figure S2.** Map of the GSEA on DEGs in the comparison between non-ePM and ePM. Pathways are indicated with brown dots. Genes are colored based on their fold change as indicated in the legend. Edges connect genes to the pathway they belong to.