



Review

The *Reeler* Mouse: A Translational Model of Human Neurological Conditions, or Simply a Good Tool for Better Understanding Neurodevelopment?

Laura Lossi ¹, Claudia Castagna ¹ , Alberto Granato ^{2,*} and Adalberto Merighi ^{1,*}

¹ Department of Veterinary Sciences, University of Turin, I-10095 Grugliasco (TO), Italy; laura.lossi@unito.it (L.L.); claudia.castagna@unito.it (C.C.)

² Department of Psychology, Catholic University of the Sacred Heart, I-20123 Milano (MI), Italy

* Correspondence: alberto.granato@unicatt.it (A.G.); adalberto.merighi@unito.it (A.M.); Tel.: +39-02-7234-8588 (A.G.); +39-011-670-9118 (A.M.)

Received: 9 October 2019; Accepted: 28 November 2019; Published: 1 December 2019



Abstract: The first description of the *Reeler* mutation in mouse dates to more than fifty years ago, and later, its causative gene (*reln*) was discovered in mouse, and its human orthologue (*RELN*) was demonstrated to be causative of lissencephaly 2 (LIS2) and about 20% of the cases of autosomal-dominant lateral temporal epilepsy (ADLTE). In both human and mice, the gene encodes for a glycoprotein referred to as reelin (Reln) that plays a primary function in neuronal migration during development and synaptic stabilization in adulthood. Besides LIS2 and ADLTE, *RELN* and/or other genes coding for the proteins of the Reln intracellular cascade have been associated substantially to other conditions such as spinocerebellar ataxia type 7 and 37, *VLDLR*-associated cerebellar hypoplasia, *PAFAH1B1*-associated lissencephaly, autism, and schizophrenia. According to their modalities of inheritances and with significant differences among each other, these neuropsychiatric disorders can be modeled in the homozygous (*reln*^{-/-}) or heterozygous (*reln*^{+/-}) *Reeler* mouse. The worth of these mice as translational models is discussed, with focus on their construct and face validity. Description of face validity, i.e., the resemblance of phenotypes between the two species, centers onto the histological, neurochemical, and functional observations in the cerebral cortex, hippocampus, and cerebellum of *Reeler* mice and their human counterparts.

Keywords: reelin; LIS2; ADLTE; autism; schizophrenia; translational models; GABAergic interneurons; dendritic spines; forebrain; cerebellum

1. Introduction

Neuronal migration and precise setting during neurogenesis depend, among others, on reelin (Reln), a 388 kDa glycoprotein secreted by certain neurons within the extracellular matrix [1,2]. The name was given to the protein after the detection of its coding gene, and the acknowledgement that its lack was causative of the mouse *Reeler* mutation [3], which was described, about half a century before, consisting in a form of ataxia [4]. The mutation is autosomic and shows recessive transmission. Consequently, only homozygous recessive *Reeler* mice (*reln*^{-/-}) are totally devoid of Reln and have a definite phenotype. Behaviorally, the latter consists of dystonia, ataxia, and tremor; structurally it primarily affects the design of the cerebral cortex, hippocampus, and cerebellum [5,6]. Contrarily to the mutants, the phenotype of heterozygous *Reeler* mice (*reln*^{+/-}) is normal, but, interestingly, these animals may be translational models of certain human neuropsychiatric disorders [7].

Shortly after the original discovery, it became clear that the mouse gene (*reln*) had a very high homology to that in humans (*RELN*) [8]. Then, a few years later, it was shown that autosomic recessive

mutations of the *RELN* gene were linked to a form of lissencephaly with cerebellar hypoplasia (LCH) [9], with associated findings suggested that *RELN* was linked to some neuropsychiatric conditions [10], and *RELN* was demonstrated to be reduced in the cerebellum of autistic patients after Western blotting and immunodetection [11].

Determining a good translational mouse model for a neuropsychiatric condition needs construct, predictive, and face validity [12]. Rigorously, construct validity only relates to transgenic mice, but, in a broader definition, it also comprehends the syndromic models and the spontaneous DNA mutations linked to the phenotype under study. In other words, this factor defines the similarity of the disease between the mouse and the human disorder in terms of the causal gene(s) as e.g., deduced from gene association and linkage analysis. As mentioned above, LCH is a human monogenic condition caused by a mutation in *RELN*. Therefore, the *Reeler* mouse fully meets the criterion of construct validity for the condition. There is also evidence for genetics to be associated with the etiology of several neuropsychiatric conditions, such as autism and schizophrenia, but, as the result of their multidimensional clinical symptoms, causal gene(s), if any, persist to be undiscovered [13]. Nonetheless, there are numerous genes associated with the human autistic pathology after analysis of Mendelian disorders (syndromes), rare mutations, or association studies; see e.g., [14].

Predictive validity, i.e., the similarity of the response to cures in humans and mice is difficult to establish, in the nonexistence of a recognized therapy in humans [14]. Thus, in the context of this discussion, face validity, i.e., the resemblance of the model phenotype to that of the human disorder, is the most important parameter to consider.

Assessment of face validity in neuroscience translational studies requires a careful consideration of their behavioral and structural phenotypes. Broadly speaking, there are contradictory opinions as regarding the repetition in mouse of the human behavioral neuropsychiatric changes. This was, to some extent, predictable, as only a few trials, such as e.g., pre-pulse inhibition (PPI), which records sensory-motor responses, are highly comparable with only minimal modifications in the two species [15]. Notably, the issue has been the subject of several reviews on rodent models of autism, e.g., [16]. The conclusion of these surveys was that, although most of the models that have been used in drug discovery display behaviors with face validity for the human symptoms (i.e., deficits in social communication and restricted interests/repetitive behaviors), many drugs that were found to be useful in ameliorating these autism-related behaviors in mice were ineffective in humans.

Therefore, it becomes imperative to compare the structural alterations of the brains in the two species to substantiate or invalidate the models. We here summarize the state-of-art knowledge on the translational validity of homozygous (*reln*^{-/-}) and heterozygous (*reln*^{+/-}) *Reeler* mice with reference to the most common neuropsychiatric conditions directly or indirectly related to *RELN*. Because of its importance, we will primarily focus onto the brain structural modifications at magnetic resonance imaging (MRI) and histopathology in the two species.

2. The Reelin Gene and Protein

In humans, *RELN*, which has 94.2% homology with the mouse orthologue [8], is in chromosome 7q22 [17] and encodes for REELIN (RELN), a large glycoprotein of the extracellular matrix. The murine gene (*reln*) that also encodes for Reelin (Reln) was originally identified as the mutated gene in the *Reeler* mouse, which displays, among others, irregular lamination of the cerebral and cerebellar cortices, with an inversion of the regular 'inside-out' design observed in mammals [3,18]. The mouse and the human proteins have a similar size of 388 kDa. The structure of the protein recalls that of certain cell adhesion molecules, which specific cell types produce during brain and spinal cord development.

In the neocortex, the Cajal–Retzius cells synthesize the glycoprotein and secrete it into the extracellular space [19]. Then, in post mitotic migrating neurons, Reln activates a specific signaling pathway that is required for proper positioning of these neurons. Northern blot hybridization showed that other areas of the fetal and postnatal brain also express the protein, with levels particularly high in cerebellum.

Reln is part of a signal transduction pathway that includes the apolipoprotein E2 (ApoER2), the very low-density lipoprotein receptors (VLDLR) and the cytoplasmic protein Dab1 [20]. Notably, the brain phenotype of mice with disruptions of *mDab1* or of both *apoER2* and *vldlr* closely resemble the brain of the *Reeler* mouse [21]. Another gene that interacts with the components of the Reln signaling pathways is platelet-activating factor acetyl hydrolase IB subunit α (*PAFAH1B1*), also referred to as *LIS1* [22].

3. RELN-Related Human Neurological Conditions and Their Mouse Counterparts

Several human neurological conditions have a direct or indirect link with *RELN* and its encoded protein, as well as with the components of the RELN signaling pathway (Figure 1 and Table 1). We will briefly describe these conditions below, aiming to put in the better perspective those features that may be useful for well understanding the translational relevance of the *Reeler* mouse.

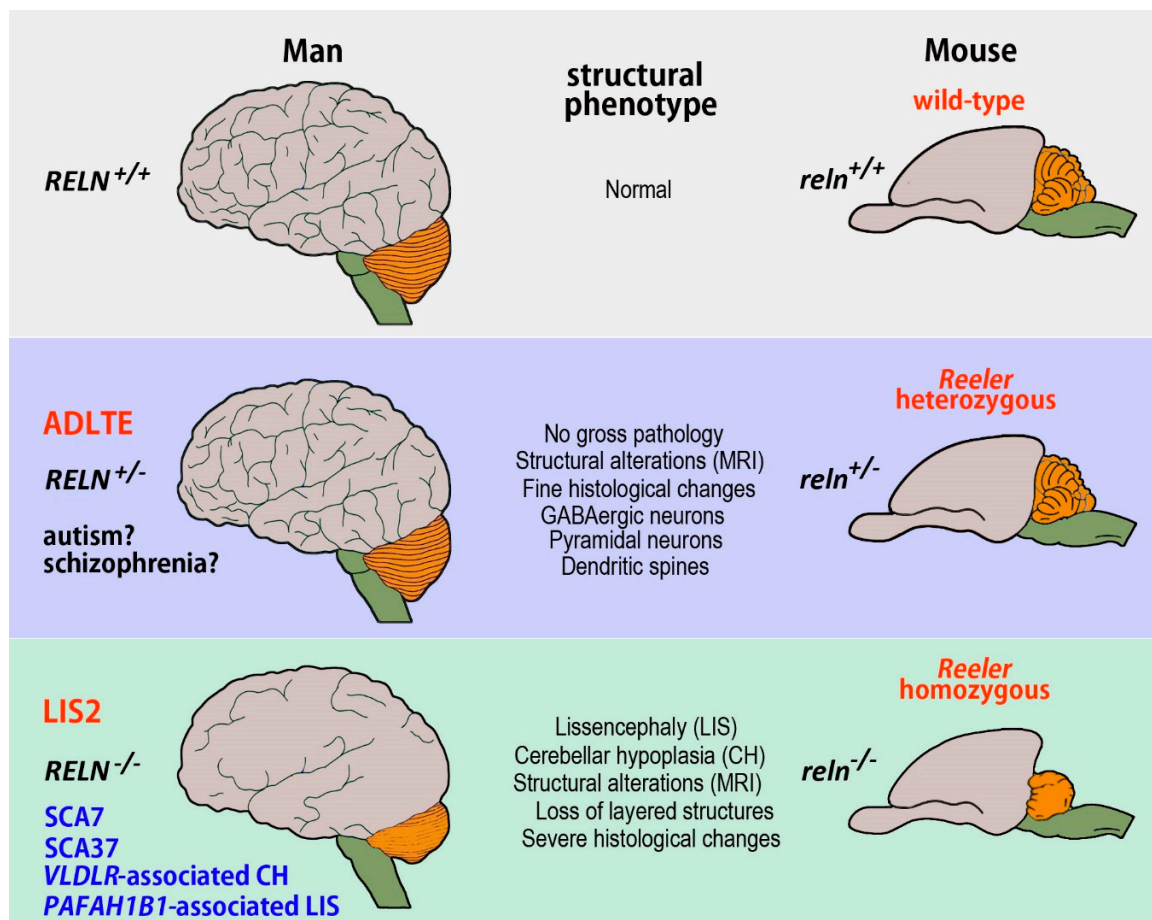

Figure 1. Summary of the most relevant human pathologies modeled in the *Reeler* mouse. The monogenic conditions provoked by the *RELN* gene, i.e., ADLTE and LIS2, are in red, those related to genes encoding for the proteins of the Reln intracellular cascade or only tentatively linked to RELN are indicated in blue. Autism and schizophrenia, which have a complex multifactorial etiology, are in black with an interrogative mark to underline the still tentative association of the two disorders with *RELN*. Abbreviations: ADLTE autosomal-dominant lateral temporal epilepsy, LIS2 lissencephaly 2, PAFAH1B1 platelet-activating factor acetyl hydrolase IB subunit α , *RELN* reelin gene (human), *reln* reelin gene (mouse), SCA37 spinocerebellar ataxia type 37, SCA7 spinocerebellar ataxia type 7, VLDLR very low-density lipoprotein receptor.

Table 1. Summary list of the human neurological conditions related to the *RELN* gene.

| Disease | Transmission | Causative Gene(s) | Reeler Mutants of Translational Interest | Other Mouse Models |
|--|----------------------------------|--|--|--|
| LIS 2 | Autosomal recessive | <i>RELN</i> | Homozygous | see text |
| ADLTE | Autosomal dominant | <i>RELN</i> (in 17.5% of cases) | Heterozygous | <i>LG11</i> -mutated |
| <i>VLDLR</i> -associated cerebellar hypoplasia | Autosomal recessive | <i>VLDLR</i> | Homozygous | <i>VLDLR</i> knock-out |
| SCA37 | Autosomal dominant | <i>DAB1</i> | Homozygous | <i>DAB1</i> knock-out <i>apoER2</i> knock-out |
| <i>PAFAH1B1</i> -associated lissencephaly | Autosomal dominant | <i>PAFAH1B1</i> | Homozygous | <i>Lis1</i> ^{+/-} |
| SCA7 | Autosomal dominant | <i>ATXN7</i> | Homozygous | SCA7 knock-in |
| Autism | Isolated cases Multifactorial | see https://omim.org # 209850 | Heterozygous | see text |
| Schizophrenia | Autosomal dominant | see https://omim.org # 181500 | Heterozygous | see text |

Note that only LIS2 and autosomal-dominant lateral temporal epilepsy (ADLTE) have a demonstrated link with *RELN*. *RELN* may be relevant for *LIS1*.

3.1. Neurological Conditions Caused by *RELN* Mutations

Several diseases are based on mutations of *RELN* or of genes encoding for proteins associated with the *RELN* signaling pathways. Among these, lissencephaly 2 (LIS2) and autosomal-dominant lateral temporal epilepsy (ADLTE) are of relevance to the present discussion as they have a clear genetic link with *RELN*.

3.1.1. Human Lissencephalies and the Homozygous *Reeler* Mouse

Human lissencephalies are a group of cortical malformations that are consequent to neuronal migration disorders. Broadly speaking, the structural phenotype in lissencephalies ranges from a thickened cortex and complete absence of sulci (agyria) to a thickened cortex with a few, shallow sulci (pachygyria) [23]. The main feature of classic lissencephaly, formerly referred to as type I lissencephaly but today named lissencephaly 1 (LIS1), is a marked thickening of the cerebral cortex with a posterior to anterior grade of severity. An anomalous neuronal migration in the interval between the ninth to the thirteenth week of pregnancy causes LIS1, resulting in an assortment of agyria, mixed agyria/pachygyria, and pachygyria. An abnormally thick and ill ordered cortex with four highly disorganized layers, diffuse neuronal heterotopia, enlarged cerebral ventricles of anomalous shape, and, often, hypoplasia of the corpus callosum are typical of LIS1 [24]. The basal ganglia are normal, except that the anterior limb of the internal capsule is usually not noticeable, and, most often, the cerebellum is normal as well.

Lissencephalies are now classified based on brain imaging results and molecular investigation [25], as they have been associated with mutations in several genes such as *LIS1* (*PAFAH1B1*; MIM#601545), *DCX* (Doublecortin; MIM#300121), *ARX* (Aristaless-related homeobox gene; MIM#300382), *RELN* (Reelin; MIM#600514), *VLDLR* (MIM#224050) and *TUBA1A* (α tubulin 1a) [26]. Some rare forms of lissencephaly (LCH) are associated with a disproportionately small cerebellum.

Lissencephaly 2

a) Humans

Lissencephaly 2 (LIS2) also referred to lissencephaly syndrome, Norman–Roberts type or Norman–Roberts syndrome (OMIM #257320) is associated with *LIS1* but displays several specific clinical features. In 2000, Hong and colleagues were the first to describe an autosomal recessive form of lissencephaly that, at MRI, also exhibited severe alterations of the cerebellum, hippocampus, and brainstem. More specifically, these alterations consisted of a thickening of the cerebral cortex with a simplified convoluted pattern that was particularly evident in the frontal and temporal lobes, whereas the parietal and occipital lobes were almost normal. The hippocampus was unfolded and flattened,

lacking definable upper and lower blades. The corpus callosum was thin and the lateral ventricles enlarged. The cerebellum was clearly smaller than in the normal brain, hypoplastic, and devoid of folia. Authors also showed that the responsible gene mapped to chromosome 7q22 and that the condition was associated with two independent mutations in *RELN*, resulting in low or undetectable amounts of RELN after Western blots analysis of the patients' serum [9]. Two other unrelated groups of patients, later, presented the same type of LIS2 [27]. They were children that, at MRI, displayed a 5–10 mm thick cerebral cortex, a malformed hippocampus and a very hypoplastic cerebellum, almost completely devoid of folia. As LIS2 is a rare disease, there are very limited histopathological data on the condition. To our knowledge, the only post-mortem description of a male fetus with Norman–Roberts syndrome reported the occurrence of a four-layered cerebral cortex (Figure 2A,B), a well-developed cerebellum with organized folia, and heterotopia of the dentate nucleus [28].

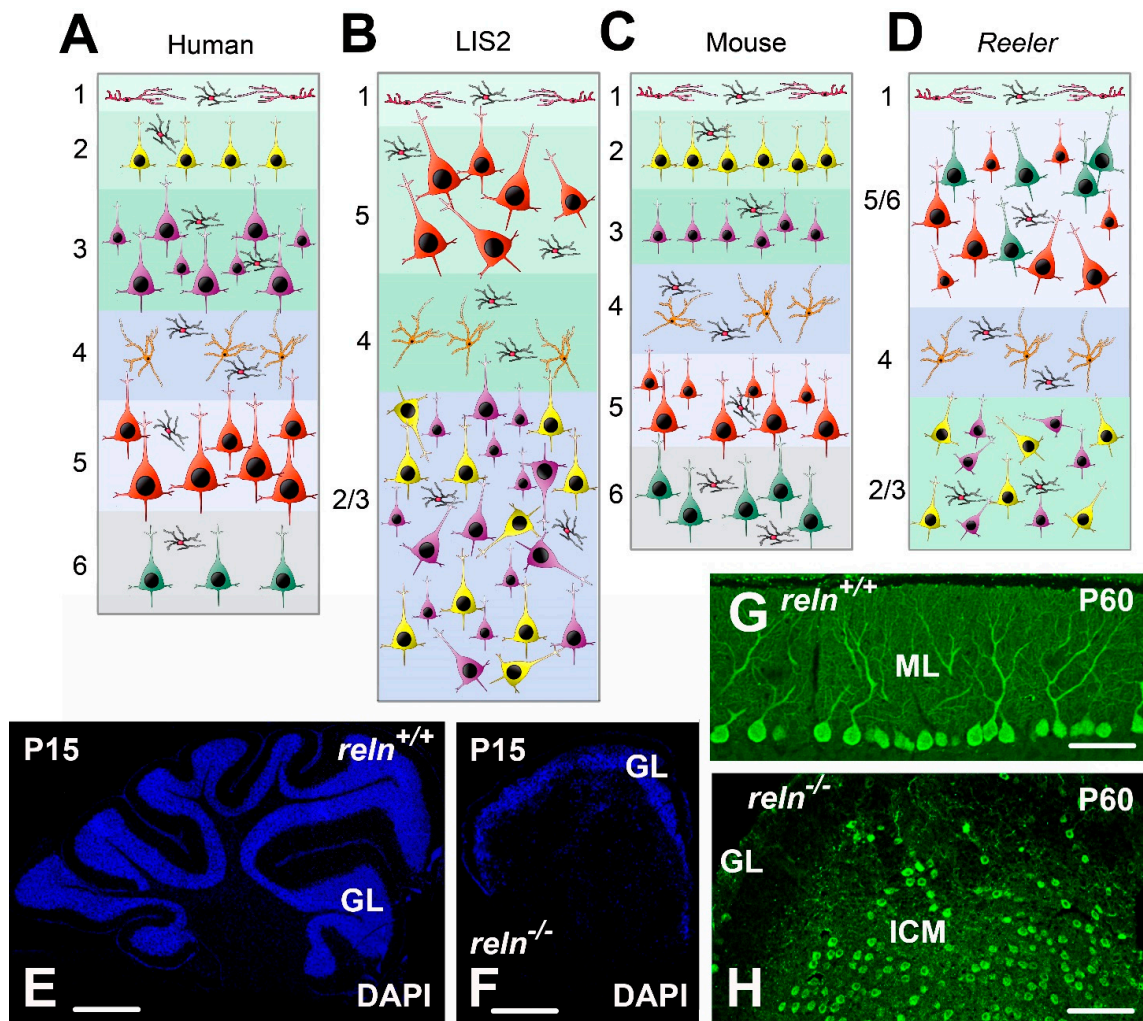

Figure 2. Structural alterations in human, LIS2, and homozygous *Reeler* mouse (A–D); modifications of the neocortex architecture in human LIS2 (B); and *Reeler* mutation (D); compared to healthy controls (A,C). After MRI imaging, the human LIS2 cortex is thicker than normal, whereas there are apparently no thickness changes in mouse. Note that in both species the pathological neocortex only consists of four layers, with an upside-down layer disposition mainly affecting the pyramidal neurons that are also irregularly oriented compared to their usual positioning in normal individuals/mice. Pyramidal neurons are in different color and sizes according to their position in cortical layers. Stellate spiny cells of layer 4 are orange. Inhibitory interneurons are black with a red nucleus. Cajal–Retzius cells of layer 1 are red.

(E–H): Structural alterations in the *Reeler* mouse cerebellum; (E) sagittal sections of the P15 cerebellum in a normal *reln*^{+/+} mouse; and (F) a *Reeler reln*^{-/-} mouse: the *Reeler* cerebellum is much smaller and devoid of folia, with a smooth surface. (G) Misalignment of the Purkinje neurons in the P60 cerebellum of the *Reeler* mouse. After calbindin 28 kDa immunostaining, the Purkinje neurons are well aligned in a monolayer below the molecular layer in *reln*^{+/+} mice. They, instead, form a large internal cellular mass within the white matter in *reln*^{-/-} mutants (H). Abbreviations: DAPI = 4',6-Diamidino-2'-phenylindole; GL = granular layer of the cerebellar cortex; ICM = internal cellular mass; ML = molecular layer of the cerebellar cortex; P = postnatal day.

b) *Reeler* Homozygous Mice

Alterations in *Reeler* homozygous recessive mice fully recapitulate those in human LIS2 (Figure 1). Due to obvious technical and practical reasons, the amount of MRI data in mouse is by far less abundant than in patients, whereas mice have provided extensive histopathological information. The first MRI description of the neuroanatomical phenotypes in homozygous (and heterozygous) mice using morphometry and texture analysis, led to conclude that the structural features of the *Reeler* brain most closely copied the MRI phenotype of LIS2 patients [29]. Indeed, the *reln*^{-/-} mice had a smaller brain, but larger lateral ventricles compared to wild-type littermates. Sharp differences existed in the olfactory bulbs, dorsomedial frontal and parietal cortex, certain districts of the temporal and occipital lobes, and the ventral hippocampus where gadolinium-based active staining demonstrated a general disorganization with differences in the thickness of individual hippocampal layers. The cerebellum also resulted profoundly affected by the mutation and appeared strongly hypoplastic. A subsequent study, based on the use of manganese-enhanced MRI (MEMRI) to better detect the cortical laminar architecture, compared the MEMRI signal intensity in the cerebral cortex of normal and mutant mice. The authors of this survey observed that signal was low in cortical layer 1, increased in layer 2, decreased in layer 3 until mid-layer 4, and increased again, peaking in layer 5, before decreasing through layer 6. In *Reeler* there were, instead, no appreciable changes in signal intensity, an observation consistent with the absence of cortical lamination after histological examination [30]. A more recent and very elegant study has employed diffusion tractography imaging (DTI) to perform an in vivo origin-to-ending reconstruction of the mouse somatosensory thalamo-cortical connections and demonstrated an extensive remodeling in *Reeler* mutants because of the highly disorganized cortical lamination [31].

In keeping with the results of imaging studies, at gross anatomical examination the *reln*^{-/-} mouse brain was atrophic, as total volume in mutants decreased of about 19% when compared to normal mice [29]. Such a reduction was particularly evident in the cerebellum (Figure 2E,F) that also displayed a very limited degree of foliation. Therefore, also the gross anatomy of the *Reeler* brain closely resembled that of the LIS2 human brain.

In general, it seems that the histological anomalies in mutants depended on an abnormal migration of neurons, rather than an alteration in cell fate determination or axonal guidance. Among these anomalies, the most distinguishing ones are that the cerebral and cerebellar cortices lose their layered structure, in accordance with the MEMRI observations [30]; numerous neuronal nuclei disappeared or, at least, became hardly recognizable in several brain regions; and neurons often displayed an ectopic position. Table 2 summarizes the most important structural anomalies of the *reln*^{-/-} CNS without taking into consideration the histological alterations in the cerebral cortex, hippocampus and cerebellum, as we will analytically discuss the phenotype of these brain areas in the following sections. Detailed descriptions of the morphological phenotype of the *Reeler* mouse CNS can be found e.g., in [29,32].

Table 2. Main histopathological changes in the homozygous *Reeler* mouse.

| Division of CNS | Region/Division | Subdivision/Nucleus | Type(s) of Alteration | Ref | |
|-----------------|----------------------------|--|--|--|--------|
| Forebrain | Olfactory bulb | | <ul style="list-style-type: none"> Slight disruption of the glomerular layer. Numerical reduction and clustering of granule cells | [33,34] | |
| | Striatum | | <ul style="list-style-type: none"> Decreased PV-immunoreactivity | [35] | |
| | Diencephalon | Mammillary bodies | <ul style="list-style-type: none"> Misrouting of GnRH neurons to the cerebral cortex Alteration of projections to hippocampus | [36] [37] | |
| Midbrain | Rostral colliculus | | <ul style="list-style-type: none"> Loss of individual limits in the three more superficial layers Spread of corticotectal projections Anomalies of retinotectal projections | [38] | |
| | Mesencephalic nucleus of V | | <ul style="list-style-type: none"> Spread of neurons along their route of migration | [39] | |
| | Substantia nigra | | <ul style="list-style-type: none"> Anomalous clustering lateral to the ventral tegmental area | [40] | |
| | Medulla oblongata and pons | Dorsal cochlear nucleus | | <ul style="list-style-type: none"> Partial loss of layered organization | [41] |
| | | Inferior olivary nucleus | | <ul style="list-style-type: none"> Loss of folding - Swelling | [42] |
| | | Somatic motorneurons (Nucleus ambiguus, facial and trigeminal) | | <ul style="list-style-type: none"> Slight displacement and loss of somatotopic organization (musculotopy) | [6,43] |
| Pontine nuclei | | | <ul style="list-style-type: none"> Ventral shift | [44] | |
| Spinal cord | Dorsal horn (laminae I-II) | Nociceptive | <ul style="list-style-type: none"> Abnormal neuronal positioning | [45] | |
| | Lateral horn | Preganglionic sympathetic and parasympathetic neurons | <ul style="list-style-type: none"> Abnormal neuronal positioning | [46,47] | |

The Table does not list the histopathological observations on cerebral cortex, hippocampus, and cerebellum.

Very early observations demonstrated the occurrence of dendritic anomalies in cortical and hippocampal neurons of *Reeler* mice [48,49]. The discovery of *Reln* confirmed the dendritic pathology, as not only *Reln* but also the molecules of its signaling pathway resulted to be necessary for the correct maturation and differentiation of the dendritic branches and spines in hippocampal and neocortical pyramidal neurons [50,51].

Due to the complexity of the phenomena involved in dendritic maturation, one can argue that dendritic anomalies represented a consequence of the deep cytoarchitectonic derangement occurring in *Reeler* mice rather than a primary effect of the lack of *Reln*, but observations on heterozygous mice were not supportive of this interpretation [52,53]. Interestingly, the block of the *Reln* signaling by means of specific antibodies resulted in an increased complexity of branching in the apical dendrites of layer 2/3 cortical pyramidal neurons, whereas their basal arborizations remained unaffected [54].

There are many important issues related to the structure and role of the dendritic tree of neocortical and hippocampal pyramidal neurons that make the *Reeler* mouse an important tool for the study of (forebrain) neurodevelopment. Inputs to layer 5 neurons are processed by separate compartments, with the basal dendrites receiving bottom-up information and the apical dendrite being the recipient of a feedback input from higher cortical areas, see e.g., [55]. This framework is, however, even more complex because apical dendrites span most cortical layers before reaching layer 1, where the apical tuft is located [56]. Today we know well that the type and distribution of ion channels at the neurolemma ultimately determine the electrophysiological properties of a neuron.

Essential to the function of the long apical dendrite of the pyramidal neurons is the progressively increasing density of hyperpolarization-activated cyclic nucleotide-gated (HCN) channels, proceeding from proximal to distal segments [57]. Such a gradient critically contributes to the functional distinction between dendritic compartments. Although *Reln* signaling specifies this gradient [58], 17 β -estradiol, which stimulates *Reln* expression, promoted the enrichment of HCN1 in the distal dendritic compartment of CA1 neurons without the intervention of *Reln* [59]. The evidence that *Reln* was involved in the trafficking and targeting of ion channels in cortical and hippocampal neurons suggested that their intrinsic electrophysiological properties could indeed be different in the *Reeler* mouse. However, an early study by Bliss and Chung [60] demonstrated that, despite the layering derangement, the basic synaptic organization of the hippocampus was largely unchanged in mutants.

More recently, Silva et al. [61] carried out an accurate survey dealing with the intrinsic electrophysiological properties of cortical neurons in *Reeler* mice. These authors showed that the firing pattern and synaptic responses of the pyramidal neurons were normal, but with an inverted radial distribution. Notably, these authors concluded that, although mispositioned, neurons maintained the membrane properties appropriate to their function.

The apparent discrepancy between the data demonstrating the role of *Reln* in the modulation of ion channels and the relative lack of anomalies in the intrinsic properties of cortical neurons in mutant mice might have several explanations. Other factors, such as neuronal activity [62] could be more effective than *Reln* for the modulation of membrane channel targeting. Furthermore, the complex machinery of the long apical dendrite is required when layer 5 neurons settle appropriately but might be useless for the same neurons displaced to more superficial cortical layers. Finally, future investigations based on refined electrophysiological techniques, such as direct dendritic recordings, will help to establish if indeed the cortical neurons in *Reeler* mice display subtler changes of their firing/intrinsic properties that those so far ascertained.

Reln signaling is also able to modulate key molecules of the cascade leading to synaptic plasticity, such as the NMDA receptors [63,64]. Therefore, several studies concentrated on the changes of synaptic plasticity in *Reeler* mutants. Ishida et al. [65] reported that the induction of long-term potentiation (LTP) was impaired in the CA1 region of the hippocampus, claiming that the malpositioning of some neuronal populations could account for such an alteration. On the other hand, both the overexpression of *Reln* in transgenic mice [66] and *Reln* supplementation strongly increased LTP [67]. Later, a defective LTP was observed in the hippocampus of *vldr*-deficient mice, but slice perfusion with *Reln* was able to enhance LTP in CA1 [68].

Most cortical neurons are spiny, glutamatergic pyramidal cells, whose migratory path during prenatal development follows an inside-out radial pattern from the ventricular zone to the final position [69]. *Reln* signaling is essential for the localization of pyramidal neurons to appropriate cortical layers, as reviewed in [70]. Consequently, the lack of *Reln* caused a disruption of the layered cortical organization, including abnormal positioning [71,72], as well as an increased percentage of inverted pyramidal cells [73,74] (Figure 2C,D).

Inhibitory GABAergic interneurons represent a minority population within the neocortex. Yet, their morphological, neurochemical and functional diversity likely plays a key role for the cortical function, see e.g., [75]. Unlike pyramidal neurons, interneurons originate in the ganglionic eminence of the ventral telencephalon and follow a tangential migratory path to the cortex [69]. While the malpositioning of the pyramidal neurons in *Reeler* mice is evident, it is not clear if the *Reln* signaling cascade also affects the migration of the interneurons. An answer to this latter issue came from observations on *Reeler* mutants crossed with mice expressing the green fluorescent protein (GFP) in inhibitory neurons. Thus, the results of these observations confirmed that also the cortical interneurons displayed an abnormal laminar position and morphology [76]. However, we still do not know whether interneurons' ectopy directly depends from *Reln* signaling or is rather the consequence of the malpositioning of principal pyramidal projection neurons. The debate on this issue is still open, as contradictory views exist in the literature. Namely, while some observations [77,78] argue against a direct role of *Reln*,

Hammond et al. [79] showed that only early-generated cortical interneurons were misplaced as a consequence of the ectopy of the pyramidal neurons, whereas the correct layering of late-generated interneurons seemed to be directly modulated by Reln signaling.

Other basic neurodevelopmental features, such as cortical [80] and cerebellar neurogenesis, seem to be as well regulated by the glycoprotein. Consequently, the minicolumnar organization of the cerebral neocortex appeared to be deeply affected by Reln deficiency [81] and some physiological counterparts of cortical connectivity, such as trans-synaptic signal propagation, were also impaired [82]. However, the outcome of Reln deficiency on the microcircuitry sustaining the cortical machinery is controversial and, surprisingly, the deep architectonic disorganization that follows the lack of the protein occurs in the absence of dramatic functional anomalies. Both early and more recent studies point out that the absence of Reln did not prevent the development of functionally appropriate cortical connections and maps [31,83–86]. In addition, when studied at the fine-scale electron microscopic level, the basic synaptic organization of misplaced cortical neurons was unchanged [87]. Therefore, although the laminar organization is thought to be critical for cortical computation [88,89], evidences obtained in *Reeler* mice led Guy and Staiger [90] to challenge the importance of cortical lamination, affirming that “future studies directed toward understanding cortical functions should rather focus on circuits specified by functional cell type composition than mere laminar location”.

Macroscopically, the cerebellum of the *Reeler* mouse is smaller than that of age-matched littermates (Figure 2E,F); it is club-shaped with the main axis transverse to the mid plan of the body, and has an almost completely smooth surface, with just a few superficial grooves [91]. The architecture of the *Reeler* cerebellum is profoundly different from the normal pattern, firstly because of the impairment in the complicated series of migrations made by neurons to reach their destination in the mature organ. Trajectories of migrating neurons follow two opposite directions from the surface to the depth of the cerebellum and the other way around, depending from the species, the type(s) of neurons and the developmental stages (for details see e.g., [92]). Eventually, disturbances in the migration of the cerebellar neurons make that *Reeler* mice display a cerebellum that retains several features of immaturity.

The area of the cerebellar cortex in mutants was analyzed quantitatively during postnatal (P0–P25) development and resulted to be reduced compared to age-matched controls [93]. Reduction in the extension of the cortex was particularly evident in the molecular layer and the (internal) granular layer. Physiologically, as the cerebellum matured, the molecular layer became more and more populated by the parallel fibers, but, at P25, its increase in size was about one third in the mutants compared to *reln*^{+/+} mice [93]. Post-migratory granule cells, which are born in the temporary subpial external granular layer, progressively populate the (internal) granular layer during normal cerebellar development. This process was disturbed in *Reeler*, to the extent that, from P0 to P10, the granular layer of *reln*^{+/+} mice increased about five-folds in size, but only 2.6-fold in *reln*^{-/-}, where it was significantly reduced in size to 0.62-fold that of normal mice after P10 [93]. In a different way from the cortex, the medullary body was larger in the mutants than in wild-type mice. Its progressively increasing area mainly reflected the ongoing myelination of the axons of the Purkinje neurons that abandon the cortex moving across the white matter to reach the cerebellar nuclei, as well as the expansion of the incoming afferent and departing efferent fiber systems. The mass of the medullary body augmented in relation to postnatal age irrespectively of the lack of Reln (*reln*^{-/-} 2.59, *reln*^{+/+} 1.93-fold), but, at P25, *Reeler* mice had a larger medullary body than normal mice (1.88-fold) [93]. In brief, *Reeler* mice had a reduced cerebellar cortex but a bigger medullary body than their *reln*^{+/+} littermates. The cerebellar hypoplasia was thus a consequence of a reduction in cortical magnitude and cellularity and the latter, in turn, resulted to be associated to measurable differences in the degree of cell proliferation and apoptosis, as well as imbalances in the timing of postnatal cortical maturation [93]. The same study led to conclude that density of proliferating cells was the most significant predictive factor to determine the cortical cellularity in *Reeler* [93]. Therefore, beside the well-defined consequences onto neuronal migration, the lack of Reln also caused a calculable deficit in neuronal expansion. Ultrastructurally, the cerebellar

neurons underwent several different forms of programmed cell death during postnatal development and the deficit of *Reln* affected the kind and grade of neuronal death [94].

Perhaps the most striking histological feature in mutants is the lack of alignment of the Purkinje neurons to form a discrete intermediate layer in the cerebellar cortex (Figure 2G,H). Thus, in *Reeler*, only about 5% of the Purkinje neurons were in a normal position, 10% were still inside the cortex but in the granular layer, and the remaining 85% formed an internal cellular mass intermixed with the white matter [95–97]. Ultrastructurally, in *Reeler* there was a reduction in the density of the contacts between the Purkinje neurons and the parallel and climbing fibers, from P5 onward [98]. Functionally, both the normally placed Purkinje neurons and those ectopically dislocated in the granular layer displayed a 0–1 response to stimulation, indicating that, as in normal mice, they received a synaptic contact by a single climbing fiber. The Purkinje neurons in the internal cellular mass, instead, showed intensity-graded responses to electrical stimulation, as several climbing fibers provided them with a convergent input [95], likely as a failure of physiological pruning to occur [99]. Neurochemically, there were no obvious variations between normal mice and the mutants in the temporal expression of some widely diffused neuronal and glial markers (NeuN, vimentin, calbindin, GFAP, Smi32, GAD67) during postnatal development [93], but the Bergmann glia was misplaced in *Reeler* [100].

To conclude, the histological and electrophysiological observations in *Reeler* mutants suggest that similar structural and functional alterations may also occur in LIS2 patients, particularly in relation to the postnatal growth retardation, severe intellectual disability, and spasticity observed in affected subjects (see also <https://www.orpha.net/>).

Lissencephaly 3

TUBA1A mutations [101,102] cause lissencephaly 3 (LIS3), another human condition that has a mouse counterpart. *TUBA1A* chiefly occurs in cortical, hippocampal, cerebellar and brainstem post-mitotic neurons, with expression falling soon after birth but persisting through adulthood [103]. The mouse phenotype consists, among others, in a failure of the cerebellar Purkinje neurons to migrate, so that, similarly to *Reeler*, they remain entrapped into the medullary body, where they form a series of streaks intermingled with the neurons of the cerebellar nuclei [104]. Several other mutations of *TUBA1A* exist in humans. They give rise to a predominant phenotype of LCH, which also shows irregularities of the corpus callosum and the basal ganglia/internal capsule [105].

3.1.2. Autosomal-Dominant Lateral Temporal Epilepsy and the Heterozygous *Reeler* Mouse

ADLTE, also referred to as autosomal dominant epilepsy with auditory features, partial epilepsy with auditory aura or partial epilepsy with auditory features, is a genetic epileptic syndrome, clinically showing typical focal seizures in response to specific sounds. ADLTE is genetically heterogeneous, and mutations in the leucine-rich, glioma inactivated 1 gene (*LGII*) account for fewer than 50% of affected families. Very recent observations demonstrated that heterozygous *RELN* mutations give rise to a classic ADLTE syndrome, clinically identical to that associated with mutations of *LGII*. Seven different heterozygous missense mutations in *RELN* were, in fact, described in some unrelated families of Italian ancestry with familial temporal lobe epilepsy-7 (ETL7–OMIM #616436) [106]. Incidence was 17.5% over the total number of families studied that were specifically suffering by lateral temporal lobe epilepsy [106]. By three-dimensional modeling, the same authors anticipated that the outcomes of these mutations would be protein structural defects and misfolding. Some of the affected individuals displayed a reduction up to 50% of their serum levels of the 310 kDa *RELN* isoform in comparison to healthy subjects and thus, very likely, the mutations also resulted in a loss of function. In a subsequent study on the same patients, 1.5 T MRI scans were not useful in detecting structural anomalies of the brain [107]. Similarly, in a very recent study on an 18-year old ADLTE patient, 3T MRI brain scans could not provide relevant information on indistinct grey-white matter connections, voxel-based morphometry, and cortical thickness [108]. However, analysis of functional connectivity with high-density electroencephalography (HdEEG) revealed greater local synchrony in

the left temporal (middle temporal gyrus), left frontal (supplementary motor area, superior frontal gyrus), and left parietal (gyrus angularis, gyrus supramarginalis) regions of the cerebral cortex and the cingulate cortex (middle cingulate gyrus) as compared to normal subjects [108].

As the discovery of RELN mutations in ADLTE is a quite recent finding, there are, at present, no observations on heterozygous *Reeler* mice focused to ascertain possible similarities with the human phenotype. Like ADLTE patients, *reln*^{+/-} mice display a 50% reduction of Reln in their serum. Therefore, it would be interesting to investigate whether sound-triggered epileptic manifestations also occur in these animals. A very recent study has demonstrated that optogenetic stimulation of the parvalbumin (PV) immunoreactive GABAergic neurons of the mouse basal forebrain can modulate the cortical topography of auditory steady-state responses [109]. As the regional distribution of these neurons displayed relevant differences in *reln*^{+/-} mice compared to wild-type animals [110,111], any phenotypic alteration may be of interest to shed additional light onto human ADLTE. Finally, a very latest report has provided proof of concept that HdEEG can be used to record electrical activity from the mouse brain in a model of juvenile myoclonic epilepsy [112]. Therefore, one can envisage applying such an approach to analyze the brain electrical pattern in *reln*^{+/-} mice aiming to collect data for translational comparison with ADLTE.

3.2. Human Conditions Caused by Mutations of Genes of the Reln Intracellular Pathway and Their Mouse Correlates

In general, the brain phenotype of the human monogenetic conditions that are consequent to mutations of the genes coding for the proteins of the RELN intracellular signaling pathway is similar to that of the *reln*^{-/-} mouse brain, except that, in certain cases, differently from *Reeler*, the human cerebellum is normal at MRI and gross anatomical observation (Figure 1). We will briefly describe these conditions below.

3.2.1. VLDLR-Associated Cerebellar Hypoplasia

VLDLR-associated cerebellar hypoplasia is an autosomal recessive genetic form of non-progressive congenital ataxia [113]. The main clinical symptom of the condition is a predominantly truncal ataxia with retarded ambulation, so that children either learn to walk after six years of age or never walk without aid. Dysarthria, strabismus, moderate-to-profound intellectual disability, and seizures are other features of the disorder. MRI findings comprise hypoplasia of the inferior portion of the cerebellum, affecting both the vermis and the hemispheres; pachygyria of the cerebral hemispheres with a negligibly but uniformly thickened cortex in the absence of a neat anteroposterior gradient, reduction in size of the brainstem, particularly the pons. The condition is monogenic, and due to mutations in VLDLR.

Vldlr only knock-out mice did not show the drastic brain phenotype that can be seen in double knock-out mice devoid of *vldlr* and *apoER2*, which, instead, recapitulate in full the phenotypic alterations of *Reeler* mutants or *dab1* knock-out mice [21,114]. As Reln interacts with both Vldlr and ApoER2, clear functional differences in how these two receptors transduce the glycoprotein signal have been postulated [114]. That the interaction of Reln with Vldlr occurs with much lower affinity than with ApoER2 [115] could explain the less severe phenotype of the *vldlr* knockout mice compared to *Reeler*. Remarkably, alterations that in mouse followed the knocking-out of *vldlr* were particularly noticeable in cerebellum and consisted in failure of the Purkinje neurons to form a well-defined monolayer and reduction of their dendritic arbor [114]. They thus recall in full the human MRI phenotype of VLDLR-associated cerebellar hypoplasia.

3.2.2. Spinocerebellar Ataxia Type 37

Spinocerebellar ataxia type 37 (SCA37) is a late onset syndrome that affects adults, with dysarthria, slowly progressive gait and limb ataxia, severe dysmetria in the lower extremities, mild dysmetria in the upper extremities, dysphagia, and abnormal ocular movements. In most cases, the first clinical signs encompass tumbles, dysarthria, or stiffness followed by a typical cerebellar syndrome. The early

presence of altered vertical eye movements is a characteristic clinical feature of SCA37 that foregoes the symptoms of ataxia. The progression is slow and affected individuals usually become wheelchair bound between ten and thirty-three years after the onset of the disease [116]. At MRI, there is an initial atrophy of the vermis. Later, atrophy rapidly affects the entire cerebellum, without alterations of the brainstem [117]. Molecular analysis has shown that an unstable repeat insertion in *DAB1* is the cause of the cerebellar degeneration and, on the basis of the genetic and phenotypic evidence, the mutation has been proposed as the molecular basis for SCA37 [118].

Notably, the *dab1* deficient mice that derived from a spontaneous mutation called *Scrambler* or from gene knockout were phenotypically indistinguishable from the homozygous *Reeler* mice [119].

3.2.3. PFAFH1B1-Associated Lissencephaly/Subcortical Band Heterotopia

PFAFH1B1-associated lissencephaly/subcortical band heterotopia, also referred to as *LIS1*-associated lissencephaly/subcortical band heterotopia, encompasses Miller–Dieker syndrome (MDS), isolated lissencephaly sequence (ILS) and, infrequently, subcortical band heterotopia (SBH) [120]. MRI findings for lissencephaly are the absence or the abnormal broadening of cerebral gyri, and the aberrant thickness of the cerebral cortex. Less frequently, it may be possible to observe an enlargement of the lateral ventricles, mild hypoplasia of the corpus callosum and of the cerebellar vermis. In *PFAFH1B1*-associated SBH, just beneath the cortex of the parietal and occipital lobes there are subcortical bands of heterotopic gray matter separated from the superficial cerebral cortex by a thin layer of white matter. Histologically, the cerebral cortex in *LIS1*-associated lissencephaly consists of four layers: a poorly defined marginal zone, which, however, has a very high cell density; a superficial neuronal layer with diffusely scattered neurons; a deeper neuronal layer with relatively sparse neurons; and a deepest neuronal layer with neurons arranged in columns.

The architectural alterations of the human cerebral cortex and hippocampus can be somewhat recapitulated in genetically engineered mice. For example, the overexpression of *pafah1b1* disturbed neuronal migration and layer formation in the developing cerebral cortex [121], whereas *lis1* deficiency in homozygous mice resulted in early embryonic death and in heterozygous mice led to a derangement of the normal hippocampal organization with ectopy of the granule cells [122]. Of note, *Lis1*, the protein encoded by *Pafah1b*, is part of the Pafah1b complex and binds, downstream of the Vldlr receptor, to *Dab1* that becomes phosphorylated in response to *Reln* [123].

3.3. Human Conditions Possibly Related to *RELN* Mutations and Their Mouse Correlates

3.3.1. Spinocerebellar Ataxia Type 7

Spinocerebellar ataxia type 7 (SCA7) is an autosomal-dominant neurodegenerative syndrome that outcomes from polyglutamine expansion of ataxin 7 (*ATXN7*). Remarkably, although *ATXN7* has a widespread expression in SCA7 patients, the pathology primarily hits the cerebellum and the retina [124]. A recently published paper suggested that *RELN* might be a formerly unidentified factor accountable for the tissue specificity of SCA7 [125].

3.3.2. Autism and the Heterozygous *Reeler* Mouse

The disorders of the autistic spectrum (ASD), which are characterized by social, behavioral, and language insufficiencies, comprise Asperger syndrome, autism, and pervasive developmental disorder-not otherwise specified (PDD-NOS). Less than 20% of these disorders, acknowledged as “syndromic autism”, derives from monogenetic diseases, most commonly fragile X syndrome and tuberous sclerosis. The remaining 80% of ASD cases are classified as “non-syndromic autism” and are widely investigated to find candidate genes that may contribute to pathology [126].

Genetics

At present autism cannot be considered, strictly speaking, a genetic disease, as one or more causative gene(s) has (have) not been found yet. The first gene association study implicating *RELN* in autism dates to 2001 [127]. However, subsequent gene population surveys yielded contrasting results [128–131]. Nonetheless, a more recent meta-analysis showed that at least one single nucleotide polymorphism (SNP) in *RELN* could be significantly associated with the risk of autism [132]. Therefore, results of SNP analysis appear to be compatible with the idea that heterozygous mutations in *RELN* may contribute to the onset of the disorder. Genetic studies on autism led to two main outcomes: 1. the more predominant existence of rare or de novo inherited mutations of a number of genes in autistic patients; 2. the discovery of certain common gene variants that contribute to the risk of autism but are also present, albeit at lower frequency, in the normal population [133]. When more than two de novo mutations occur in a gene, the latter becomes a very likely causative candidate of a disorder. There are four unique documented de novo mutations of *RELN* associated with autism [134–136], thus implicating *RELN* as a possible cause of ASD. However, although nonsense mutations are more frequent in autistic patients than in controls after whole-exome sequencing, there is not a striking gross increase of de novo mutations in the former [135]. To study autism heritability, one can also employ a different approach that distinguishes total narrow-sense heritability from that due to common gene variants. By this method, it was concluded that narrow-sense heritability of autism is ~52.4%, and that the main contribution heritability was due to common gene variants, whereas rare de novo mutations contribute only for about 2.6% of cases, but substantially influence individual liability to the condition [137]. Thus, *RELN* may primarily have a role in the individual *predisposition* to manifest autism rather than being one of the contributory causes of the disorder.

Further support for a *RELN* involvement in autism derived from the detection of reduced expression of the *RELN* transcript and protein in autistic individuals. Decreased *RELN* levels were apparent in the superior frontal cortex [10] and cerebellum of autistics as compared to controls [10,11,138]. In these areas, the levels of *RELN* mRNA were lower, as was the *DAB1* transcript, whereas *VLDLR* mRNA levels augmented.

Imaging

Imaging findings in autism have been recently reviewed [139]. Numerous observations join to prove that there is an atypical development of the brain in autistic children. Early cross-sectional studies demonstrated that the brain of these children had a higher volume than that of regularly developing subjects. However, growth curves in the two groups eventually met at later childhood. More specifically, in the 6–35-year interval, there was an initial period of brain overgrowth, and then growth slowed down or even stopped during early and late infancy to which a phase of fast reduction of the brain volume eventually followed [140]. Neuroimaging data also indicated that differences in the brain of autistic people started to be detectable within the first two years after birth, *before* clinical symptoms became obvious. There are conflicting views about the probability that an accelerated growth rate of the brain in this postnatal window goes together with the occurrence of early neurodevelopmental perturbations [139]. In relation to this, it is relevant that we still do not know when the initial neuropathological signs of autism occur, also from the paucity of studies on autistic children during the first year of life.

The mechanisms at the basis of the abnormal growth of the autistic brain are also unclear. Although most imaging studies have focused onto the gray matter of the cerebral cortex, there are data indicating that an increased amount of cerebrospinal fluid in the subarachnoid space [141] and/or a greater volume of the white matter [142] occurred in parallel to the enlargement of the autistic brain. As regarding the cerebral cortex, its surface, but not thickness, increased in the autistic brain [143].

To summarize, that an initial brain overgrowth may be a reliable biomarker for autism remains highly questionable. Thus, it seems more profitable to focus onto regional brain structural differences in a more effective search for new neuroanatomical findings of clinical relevance [139].

Before entering the description of regional MRI investigations in autism, it is important to stress that, at present, there are no specific and/or causative objective findings for the condition, but, instead, the very same regions altered in autism may be interested in other psychiatric conditions.

The individual constituents of the neural circuitries causal of ASD are well defined. They include regions of the fronto-temporal, fronto-parietal, and dorsolateral prefrontal cortex (PFC); parts of the limbic system; the fronto-striatal circuitry, and the cerebellum. Neuroimaging studies on these regions have employed different approaches such as the definition of a region-of-interest (ROI), voxel- or vertex-wise methods. Traditional ROI studies have reported atypical findings in brain areas that participate to social cognition such as the medial PFC, the anterior cingulate cortex (ACC), the inferior frontal cortex, the superior temporal sulcus, the amygdala, and the anterior insula.

The cerebellum was larger than in controls in several MRI studies on autistic patients older than three years [144], but not in younger children [143]. Differently from the cerebellum, the size of the vermis was smaller [145–147] or larger [146] or did not display any relevant difference [147], and such discrepancies possibly depend from the different clinical presentations of the condition [147,148]. It is also unclear whether there are differences in size of individual vermal lobules, as claimed by some authors [145], but not others [147]. Similarly, there were no differences between cerebellar hemispheres in one study [147], whereas another group has found the hemispheric size as the only significant structural dissimilarity between verbal and nonverbal subjects [149].

The still fuzzy picture emerging from the imaging studies onto the autistic brain makes it very difficult to compare the human and mouse data in the search for common biomarkers. To our knowledge, there are only two MRI studies on the brain of the heterozygous *Reeler* mouse. In the first, Badea and co-worker [29] reported that the total volume of the brain, the ventricular volume and the hippocampal volume correspondingly raised of about 6%, 82%, and 7% compared to normal control mice. However, after statistical analysis, they showed that these volumes were like those of *reln^{+/+}* normal mice. They also measured the areas of different parts of the brain in comparison with wild-type mice and found no differences in hippocampus and cerebellum, but an enlargement of the lateral ventricles. A more recent paper confirmed the ventricular enlargement, but found a reduction of the cerebellar volume, whereas the volume of the motor cortex as well as its thickness was unchanged [150]. Therefore, given the paucity of data in mouse and the still unclear MRI pattern in human autistic subjects, one can only conclude that, at present, the cerebellum could be a part of the brain deserving further imaging investigations for translational purposes.

Histopathology

A series of histological alterations of the whole brain occur in the autistic brain. In the first histological surveys, the only cortical area showing qualitative structural abnormalities was the ACC that, in autistic patients, lacked architectural refinement and had only a coarse lamination [151]. However, in the following decades substantial amounts of data have been collected and the list of cerebral structures displaying histopathological changes in ASD has grown substantially to include a series of cortical regions, the amygdala, the cerebellum and the brainstem, see e.g., [152,153]. Below we will briefly summarize the most significant histopathological findings in human patients and compare them to those in the heterozygous *Reeler* mouse. However, the interpretation of both human and mouse finding needs often much caution, because not all studies used sound quantitative approaches and/or proper stereological procedures.

a) Changes Affecting the Whole Brain

The diffuse alterations observed in the brains of autistic subjects at postmortem included cortical dysplasia and neuronal heterotopia, with the formation of aggregates of neuronal cell bodies in anomalous positions [154]. Other alterations, i.e., differences in size of the neuronal nucleus and perikaryon, occurred at the cytological level. These differences started being evident in young children and became more apparent in adults, but then tended to re-equilibrate with time [155].

Remarkably, there might be some compensations between different areas, as in some parts of the brain neurons were bigger, but smaller in others.

In the autistic brain there was also an increase of the neuropil extension in certain but not all cortical areas that have been investigated so far [156]. It is unclear which neuropil component(s) is (are) responsible of these volumetric variations. Fewer dendrites were, in fact, immunostained for microtubule-associated protein 2 (MAP2) in the PFC [157] and a reduction of dendritic spines was reported in hippocampus [158], but other studies reached completely opposite conclusions after examination of the pyramidal neurons from layers 2 and 5 in the frontal, temporal, and parietal cortex [159]. The issue of dendrite and dendritic spines density is quite important in the general framework of this discussion, because these parameters have been widely investigated, primarily aiming to validate the heterozygous *Reeler* mouse as a translational model.

Alterations in neuronal differentiation and migration may also occur in the autistic nervous system and, thus, the consequences of a dysregulation of these processes may be at the basis of whole brain changes in autism [154]. In spite of this, there are only a few investigations on the expression of RELN in the brain of autistic patients and, after quantitative analysis, there was no alteration in the density of layer 1 RELN+ neurons in the superior temporal lobe of the autistic brain, although these neurons represent about 70% of the total layer 1 population [160].

b) Brain Regional Changes

Forebrain

Most of the histopathological observations on the brain of autistic patients focused on the cerebral cortex and hippocampus and, broadly speaking, alterations were almost exclusively restricted to neurons. The parameters considered have been size, number, and density of the different neuronal populations, often in relation to the cortical layers or the hippocampal subfields. A point of attention in considering these studies is that, in several cases, comparative brain volume evaluations between autistic patients and controls are missing, while they are, instead, essential to settle whether modifications in cell density reflect true differences in total cell counts.

Cerebral Cortex

The autistic pathology affects several regions of the cerebral cortex.

The PFC, which plays a major role in cognitive control, displayed a general overgrowth with an increase in the number of neurons, whereas glial cells were apparently unaffected. Among the GABAergic interneurons, there was a numerical increase of the PV-immunoreactive chandelier neurons, whereas the calbindin- and calretinin-expressing neurons were unaltered [153,161–163]. However, after qRT-PCR, the levels of the RELN and GAD67 mRNAs diminished in the post-mortem PFC from autistic patients in comparison to healthy controls [164].

In the inferior frontal cortex, changes affected the small-sized pyramidal neurons that did not display numerical alterations but were of smaller size [163].

The fusiform gyrus, which intervenes in facial recognition and social interactions, had a reduced neuronal density in layer 3, whereas neurons in layers 2, 5, and 6 were less numerous, being also smaller in layers 5 and 6 [165], but these alterations were not confirmed in [166].

In the frontoinsula cortex and ACC, both intervening in emotional regulation and self and others awareness, lamination was rudimental. In the former, von Economo neurons (VENs) of layer 5 increased in number [167–169], whereas in ACC neuronal density augmented in layers 1–2 of area 24a of the left hemisphere but diminished in layers 5–6 of area 24c; size, instead, diminished in all layers of area 24b [151,170].

The anterior midcingulate cortex also displayed a numerical increase of VENs, as well as of the pyramidal neurons of layer 5 that, however, were of smaller size [171].

Lastly, the entorhinal cortex, which has a role in memory, navigation and perception of time, displayed characteristic terminal swellings, referred to as spheroids [172] that were also observed in all hippocampal subfields (see below).

Another issue of interest is the possibility that there are alterations in the minicolumnar organization of the cerebral cortex in early age onset autism [156], as it might be the case in *Reeler* mice. Specifically, it appeared that minicolumns were smaller, more numerous and with lower neuronal density in several cortical areas of autistic (and Asperger's syndrome) patients, although these observations still need to be confirmed in full [156]. Under this perspective, it may be useful to here recall some of the results on the localization of the neural cell adhesion molecule 2 (NCAM2) in the *Reeler* mouse because the molecule has also been proposed as a predisposition gene for the development of autism [173]. In mutants, NCAM2 immunopositive and negative patches formed a mosaic filled with dendritic aggregates originating from two different populations of neurons in a fashion suggestive of a minicolumnar organization [174,175]. However, one must consider these findings with much caution, as that minicolumns are indeed the fundamental modular units of neocortical organization is currently still a matter of debate, see e.g., [176] for review.

Whereas the human cerebral cortex has been widely investigated in autism, investigations on the cerebral cortex of the heterozygous *Reeler* mouse have been relatively few but reported a reduction in the levels of GAD67 [53,177] like that observed in humans. Since the studies on hippocampus led to highly comparable results in the two species, it would be of importance to undertake rigorous investigations on the number and density of the cortical neurons in *reln*^{+/-} mice, with attention to the different neurochemical populations of inhibitory interneurons. The results of these studies will be relevant, from one side, to validate the mouse model and, from the other, to confirm some numerical observations in humans that, as mentioned at beginning of this section, need validation using approaches more reliable than those often employed at histopathology.

Hippocampus and Amygdala

In humans, beside the widespread occurrence of spheroids, other general changes in hippocampus [151,158,172,178,179] consisted in a reduction of neuronal size and dendritic arbors, and these smaller neurons appeared to be more densely packed. There were also a series of specific modifications affecting the excitatory pyramidal neurons that were more numerous in CA1, but less abundant in all other adjacent hippocampal regions. The GABAergic inhibitory interneurons, instead, displayed a higher density, specifically the calbindin-immunoreactive neurons in the dentate gyrus, the parvalbumin-immunoreactive neurons in CA1 and CA3, and the calretinin-immunoreactive neurons in CA1 [151,158,172,178,179].

In the heterozygous *Reeler* mouse the hippocampus displayed reduced levels of GAD67, [53,177] that could be somewhat restored after stereotaxic injections of *Reln* [67,180]. These experiments indicated the existence of a causal link between the decrease in GAD67 expression and *Reln* haplodeficiency. In keeping with such a possibility, *Reln* supplementation could, at least partly, reverse such a decrease. Other experiments, in line with this interpretation, have confirmed that the decrease in the levels of GAD67 in heterozygous mice can be overturned, e.g., after administration of nicotine, which reduces the GAD67 promoter methylation and increases its transcription [177].

In heterozygous mice, pyramidal neurons displayed a reduction in the average length and width of their apical and basal dendritic spines [52], consistent with the decrease in the spread of the dendritic arbor of the same population of neurons in humans. Additionally, *Reln* supplementation was effective in promoting a full (apical) or partial (basal shaft) spine recovery [180]. These morphological observations are in line with a previous report showing that, in the forebrain, spines were hypertrophic in mice conditionally overexpressing *Reln* [66]. At electrophysiological recordings CA1 pyramidal neurons displayed reduced spontaneous inhibitory postsynaptic currents [181], an observation that was fully coherent with the reduction of the inhibitory input from the GABAergic interneurons observed histologically.

Synaptic plasticity is fundamental for hippocampal function. In CA1 of heterozygous mice, LTP was impaired [182] as well as long-term depression (LTD) [181], which returned to normal levels after the administration of Reln [180]. Additionally, in *reln*^{+/-} and *reln*^{-/-} mice, post tetanic potentiation (PTP), a form of short-term plasticity that depends on neurotransmitter release, was reduced in CA1 [180,183] and could be reversed by Reln [180].

Collectively these data indicate that the experimental administration of the glycoprotein was able to reverse the morphological, neurochemical, and physiological hippocampal deficits consequent to a reduction of brain Reln. Translationally, they are very important because they offer some cues for further investigations onto the autistic brain. It would be of interest to map the post-mortem distribution of hippocampal RELN in patients compared to healthy controls, to ascertain whether the pattern of immunoreactivity will be consistent between humans and mice.

In the autistic patients, several studies reported that the amygdala, which is involved in emotional learning, increased in size and displayed an augmented density of neurons within the medial, central, and cortical nuclei [151,184–187]. Neurons were, however, less numerous, although numerical variations could be age dependent. To our knowledge, Boyle et al have investigated in detail the amygdala of the homozygous *Reeler* mouse with a marker-based phenotypic approach [188], but there are no data on heterozygous mice.

Cerebellum

Analysis of cerebellar alterations in autism has attracted many efforts of the basic researchers and clinicians. The most consistent anatomic findings in autistic patients were a reduction in size of certain lobules of the cerebellar vermis (but see 3.3.2b Imaging) and a decrease in the number [186,189–192] and size [193,194] of the Purkinje neurons. The inhibitory GABAergic basket and stellate interneurons that connect with these neurons did not show quantitative differences compared to normal cerebella [195]. This observation is indicative of a late developmental death of the Purkinje neurons, as they differentiate well before the interneurons. In addition to structural observations, Western blots demonstrated a reduction of about 40% in the level of expression of RELN in autistic patients related to age and sex corresponding controls [11]. Quantitative RT-PCR also showed a drop of RELN and GAD67 mRNAs in the post-mortem autistic brain [164].

Notably many of the histological alterations in the human autistic cerebellum are like those described in *reln*^{+/-} mice. These animals displayed a progressive loss of Purkinje neurons already during the first weeks of life [35], and inferior numbers of these cells were observed in adult subjects as well [196]. Human MRI studies did not allow, at present, to ascertain whether the cerebellar vermis is hit by the pathology in its entirety or, rather, only at specific lobuli. Therefore, our group has, at first, focused its attention on five different lobules, which receive diverse types of afferent functional inputs, to analyze the number and topological organization of the Purkinje neurons in *reln*^{+/+} and *reln*^{+/-} adult mice of both sexes [197]. We have thus shown that the Purkinje neurons: 1. Displayed a lower density in *reln*^{+/-} males (14.37%) and *reln*^{+/-} females (17.73%) compared to *reln*^{+/+} males; 2. Were larger in *reln*^{+/-} males than in the other phenotypes under study, and smaller in females (regardless of the *reln* genetic background) than in *reln*^{+/+} males; 3. Were more messily arranged along the YZ axis of the vermis in *reln*^{+/-} males than in *reln*^{+/+} males and, except in central lobule, *reln*^{+/-} females.

Very recently, as many observations have associated a number of synapse-related genes in the genesis of autism and other neuropsychiatric conditions [198,199], we have examined the expression of synaptophysin 1 (SYP1) and contactin 6 (CNTN6) in the vermis of *reln*^{+/-} and *reln*^{+/+} adult mice of both genders [200].

SYP1 is a pre-synaptic marker and CNTN6 is a marker of the synapses made by the parallel fibers onto the Purkinje neurons' dendrites. Notably, there is evidence, although still to be validated in full, that SYP1 is involved in the structural alterations of the autistic synapses [189,201], and very recent observations have shown that copy number variations [202] or a truncating variant [203] of

CNTN6 are found in autistic patients. In addition, *CNTN6* mutations may be a risk factor for several neurodevelopmental and neuropsychiatric disorders [150,199,204].

In line with these human studies, we have demonstrated that *reln*^{+/-} mouse males displayed a statistically significant drop of 11.89% in SYP1 compared to sex-matched normal animals, whereas no modifications were detected comparing *reln*^{+/+} and *reln*^{+/-} females [200]. In *reln*^{+/-} male and female mice, reductions in SYP1 levels were particularly evident in the molecular layer, whereas in heterozygous mice of both sexes a reduction in *CNTN6* occurred in all the three cortical layers of the vermis. In addition, alterations in the levels of expression of SYP1 in the molecular layer of male *reln*^{+/-} mice ensued across all lobules except lobule VII, but they were limited to lobule II for the granular layer and lobule VII for the Purkinje cell layer.

Thus, the widespread reduction of SYP1 and of *CNTN6* in the molecular layer of *reln*^{+/-} male mice well matched with the autistic phenotype in humans [150].

In the vermis (and the whole cerebellum), there is proof for a topographic segregation of the areas controlling motion versus those connected to cognitive and affective functions, and the diverse lobules are coupled with precise zones of the brain and spinal cord [205]. The CNS areas that handle sensorimotor inputs are directly or indirectly connected with the anterior lobe (lobules I–V of the vermis), lobule VIII, and, to a lesser grade, with lobule VI; on the contrary, cortical association areas that collect non-motor responses are linked to lobules VI and VII. Existing clinical data indicate that the vermis is the chief target of the limbic system, and physiological and behavioral observations implicate the vermis in the regulation of emotions [206]. Therefore, the neurochemical modifications of the cerebellar cortex in heterozygous mice are fully in line with the possibility that the social and communication aberrations typical of autism rest on anomalies of the limbic system and its connections [207,208].

At post-mortem, a numerical reduction of the Purkinje neurons in the posterior cerebellum was long ago described in autistic subjects [184,209], but it did not appear to disturb the vermis [189]. Hypoplasia in lobules VI and VII was initially detected in vivo using MRI [145], but subsequent observations proved the existence of two distinct autistic subtypes related to vermian hypoplasia or hyperplasia [146]. A systematic review and meta-analysis of the accounts of structural MRI has then established that the reduction in size of lobules VI–X (i.e., the lobules included in the posterior cerebellum) showed a remarkable heterogeneity that associated to differences in time of life and intelligence quotient (IQ) merely in lobules VI–VII [210]. Other observations showed that the posterior/inferior vermis, i.e., lobules VII, VIIIb (left), and IX, was more prone to pathological deviations [211], with a decrease of the gray matter after quantitative MRI [190,212,213]. Therefore, it appears that the cerebellar phenotype of the heterozygous *Reeler* mouse is fully compatible with that in humans and that a deeper structural and neurochemical characterization may be useful to direct the discovery of new biomarkers of translational interest.

3.3.3. Schizophrenia and the Heterozygous *Reeler* Mouse

Schizophrenia is a ruinous psychiatric condition that affects about 1% of the population. Its main clinical symptoms are hallucinations, delusions, and cognitive disturbances. These symptoms derive from brain dysfunctions that derive from genetic and environmental factors [214]. However, schizophrenia is not strictly a genetic disease, although gene deletions, duplications, and variations may be risk factors for the disorder. At present, the gene(s) that could be involved in the pathology remain elusive for the most (see OMIM #181500), but a microdeletion in a region of chromosome 22, called 22q11, was recently established to be involved in a small percentage of cases [215].

Genetic studies have shown a link between *RELN* and schizophrenia [216] and, over the past ten years, many SNPs in the *RELN* gene loci occurred in parallel with the beginning and/or severity of the clinical signs [217], but results still are under debate and need further verification [218]. One should perhaps emphasize that observations on gene expression have converged to show that the genes

implicated in schizophrenia are more highly expressed during fetal than postnatal life [219], thus making more difficult to ascertain their true role in the etiology of the condition.

Imaging

Structural MRI findings in schizophrenia have been recently reviewed [220]. There is enough information to propose that the condition is associated with a continuing development of gray matter aberrations, chiefly throughout the first stages of the disease. Reduction of the depth of the cerebral cortex in the superior temporal and inferior frontal regions was reported in individuals that later became psychotic. In patients with first episode psychosis, there was, instead, a reduction in the thickness of the superior and inferior frontal cortex, and in the volume of the thalamus. In chronic schizophrenia, the gray matter decreased further in the frontal and temporal areas, cingulate cortices, and thalamus, particularly in patients with unfortunate outcomes. Structural modifications of the white matter occurred only in a small number of longitudinal studies.

As the human phenotype is still very far from clear, it is not surprising that the few MRI observations in *Reeler* mice are still insufficient to draw any definitive consideration of translational relevance (for MRI data on *Reeler* see 3.3.2 Imaging).

Histopathology

Although gross structural alterations of the brain were lacking, subtle pathological changes in specific populations of neurons and in cell-to-cell communication occurred in schizophrenic patients, see [221] for a recent review. Histopathology mainly consisted in modifications of the number and density of neurons at the level of the whole brain and/or specific neuronal subpopulations, and in morphological and neurochemical alterations of these neurons.

a) Cerebral Cortex

As discussed above for autism, the most widely investigated area of the brain has been the PFC that, in general terms, displayed an increased neuronal density and an altered neuroplasticity with age-related differences between normal and schizophrenic subjects. More specifically, a statistical meta-analysis of thirty papers published between 1993 and 2012, concluded that the density of cortical neurons increased with age irrespective of the condition, but the rate of accretion was much slower in the schizophrenics [222]. However, other cortical areas, such as e.g., the dorsal ACC, displayed no changes in neuronal and glial densities after stereological analysis [223].

The above-mentioned meta-analysis [222] has also taken into consideration the density of inhibitory neurons after immunolabeling with GAD67, PV, or calbindin, and found that it was greater in schizophrenic patients compared to controls before the age of 40, but lower thereafter.

Notably, both *Reln* and GAD67 mRNAs were downregulated in the PFC of schizophrenic subjects with no relation to neuronal damage [224]. In keeping with these observations, it appeared that in the PFC there was a vulnerability of the inhibitory circuits, with markers of the inhibitory interneurons showing some of the more consistent alterations [225]. More precisely, these alterations consisted in a reduction in the levels of the GAD67 mRNA and protein in subsets of GABAergic basket cells containing PV [222,226,227] or cholecystokinin (CCK) [226]. Notably, these two populations of basket cells are responsible of the inhibition of the pyramidal neurons giving rise, respectively, to the cortical θ and γ oscillations altered in schizophrenia. In addition, the pyramidal neurons targeted by the PV+ basket cells expressed lower levels of the GABA_A receptor $\alpha 1$ [226].

It is also interesting that the levels of *RELN* and GAD67 mRNAs in microdissected GABAergic neurons of PFC layer 1 were lower in schizophrenics, but unchanged in layer 5 of the same patients [228]. In addition, in the dorsolateral division of the PFC, the GABAergic chandelier neurons targeting the axon initial segment of the pyramidal neurons displayed remarkable neurochemical alterations. These changes were particularly evident in layers 2/3, where immunoreactivity for the GABA membrane

transporter GAT1 diminished, in parallel with an increase of the GABA_A receptor $\alpha 2$ subunit in the axons of their target pyramidal neurons [229].

Occurrence of dendritic spine pathology was another prominent feature of the schizophrenic human brain [230,231]. Spine loss mainly affected the smaller spines of the pyramidal neurons in layer 3 of the neocortex and arose during development, possibly because of altered mechanisms of generation, pruning, and/or upkeep [230].

As already mentioned in the section dedicated to autism, investigations on the cerebral cortex of the heterozygous *Reeler* reported a reduction in the levels of GAD67 [53,177], in full accordance with the human studies. A study carried out on mice whose mothers were stressed during pregnancy showed that the downregulation of Reln and GAD67 was associated with a hypermethylation of their promoters [232], this being one of the mechanisms in support for the contribution of an altered epigenetic control in the down-regulation of RELN expression in schizophrenia, see [233] for review.

b) Hippocampus

The human hippocampal pathology in schizophrenia is by far less clear than in the cortex. Some initial studies have, in fact, reported a decrease in area or overall volume of the hippocampus, or in the number, size, and density of neurons, as well as a disarray of the pyramidal cells, with greatest differences affecting the pyramidal cell density in left CA4; however, several other subsequent surveys were negative, see [234] for review. In any case, hippocampal alterations in schizophrenics are not specific, as they display several common traits with those in autism.

We have previously discussed the histological changes in the hippocampus of the heterozygous *Reeler* mice in relation to autism. These modifications recall, in toto or in part, those in schizophrenia. Additional information detailed, in individual hippocampal layers, the decrease of neuronal GAD67 in CA1, CA2 and dentate gyrus, and the reduction of PV immunoreactive interneurons in CA1 and CA2, in the perspective to validate these mice as a model of schizophrenia [111]. In translational terms, the aforementioned impairment of LTP in heterozygous mice [182] is of interest, as it also occurs in schizophrenic patients [235].

c) Cerebellum

In the cerebellum of schizophrenic patients, there was a loss of distal and terminal dendritic branches and a decrease in density of the dendritic spines of the Purkinje neurons [236]. Again, these histological alterations are not specific for the condition, being evident also in autism. In addition to such changes, in the schizophrenic cerebellum there were altered levels of expression of the general presynaptic marker SYP1, of complexin II, a marker of the excitatory synapses, but not of complexin I that, instead, labels the inhibitory synapses [237]. Thus, some of the structural changes described in the heterozygous *Reeler* mouse in relation to autism also in cerebellum recollect the human schizophrenic phenotype.

4. Does the Behavior of Heterozygous *Reeler* Mice Recall the Human Conditions Related to RELN?

The recapitulation of the behavioral modifications typical of human autism, schizophrenia, or epilepsy in heterozygous *Reeler* mice still is a subject of debate. The dissimilar outcome of behavioral experiments performed in different laboratories is not surprising, because neuropsychiatric behaviors in humans primarily regard social interaction, communication, and restricted interest, and these behaviors are, obviously, very difficult to measure objectively in mice [238].

It is perhaps worth mentioning here that most of our knowledge on the effects of Reln in the cognitive or behavioral field derives from work on mouse hippocampus. This is not surprising as this part of the brain, as discussed previously, has been the primary focus of numerous investigations also in human patients affected by neuropsychiatric disturbs. Several behaviors comparable to those observed in these human disturbs also occur in *reln*^{+/-} mice [239–241], as well as the deficits in reversal learning after visual discrimination tasks that were hypothesized to follow a diminished visual

attention [240]. In addition, testing *reln*^{+/-} mice for anxiety-related behavior, motor impulsivity and morphine-induced analgesia yielded a different behavioral profile from that of wild-type littermates in that they displayed, starting from adolescence, a decreased inhibition and emotionality. To these modifications, a small increase of impulsive behavior and different pain thresholds also occurred in adult mice [242]. Heterozygous mice were also tested in a complex series of PPI protocols (unimodal and cross-modal) to conclude that they exhibited a multifaceted configuration of changes in startle reactivity and sensorimotor gating, with both resemblances to and dissimilarities from schizophrenia [243]. At least partly in line with these latter observations, other studies failed, incompletely or in full, to validate the behavioral analogies between neuropsychiatric patients and *reln*^{+/-} mice [181,244–248]. For example, Salinger and co-workers were unsuccessful to find differences between *reln*^{+/-} and *reln*^{+/+} mice after testing gait, emotionality, social aggression, spatial working memory, novel-object detection, fear conditioning, and sensorimotor reflex modulation [244]. In another survey [246], heterozygous *Reeler* mice were evaluated for cognitive plasticity in an instrumental reversal learning task, impulsivity in an inhibitory control task, attentional function in a three-choice serial reaction time task, and working memory in a delayed matching-to-position task to conclude that there were no differences in comparison to *reln*^{+/+} littermates in prefrontal-related cognitive trials. However, *reln*^{+/-} mice were deficient in two operant tasks. From these observations, the authors concluded that heterozygous *Reeler* mice were *not* a good model for the essential prefrontal-dependent cognitive shortfalls detected in schizophrenia, although they could be useful to model learning deficits in a more general sense.

In another paper it was reported that heterozygous and wild-type mice displayed comparable levels of general activity, coordination, thermal nociception, startle responses, anxiety-like behavior, shock threshold; identical cued freezing behavior, and comparable spatial learning in Morris water maze tasks, albeit a significant decrease in contextual fear conditioned learning was observed in *reln*^{+/-} mice only [181]. These authors have then hypothesized that the pharmacological administration of Reln in heterozygous mice could restore the response to PPI. They were unable to find differences in the acoustic startle reflex among treated and untreated animals, but Reln-treated *reln*^{+/-} mice showed a substantial increase in the percent inhibition to 78-, 86- and 90-dB pre-pulse [180].

One study has specifically focused onto the *reln*^{+/-} mouse behavioral phenotype in young (P50–70) and fully adult (older than P75) animals to conclude that they were not useful to model schizophrenia [245]. An ample series of behavioral test was used (Irwin test; rotarod; spontaneous locomotor activity; social behavior; light-dark transition; startle response and pre-pulse inhibition; hot plate). Heterozygous mice were like their wild-type littermates at either age, though completely adult male *reln*^{+/-} mice were involved in social exploration for a longer time. In addition, performance on the rotarod deteriorated with age.

Indeed, age appeared to be a further issue of complexity. In fact, adult *reln*^{+/-} mice did not display discernible changes in activity, motor coordination, anxiety, or environmental perception compared to wild-type littermate controls. However, juvenile animals displayed not as much of anxiety- and risk assessment-related behaviors in the elevated plus-maze [182,241]. In addition, in one of these two studies it was demonstrated that young *reln*^{+/-} mice had a hippocampal-dependent shortfall in associative learning and impulsivity–anxiety-related behavior [182]. Additionally, one study, starting from the clinical observations that reported the occurrence of vocal and motor anomalies in autistic patients, has described that *reln*^{+/-} mice had a general delay in the development of their repertoire of neonatal vocal and motor behaviors [249].

Finally, one must consider that gender apparently influenced some behaviors, although very few studies have focused on this issue. Among these studies, young heterozygous female mice were described to be more active in the light/dark transition test than the heterozygous males that were, instead, more aggressive than females during social interaction [241].

5. Usefulness of the *Reeler* Mouse in Translational Studies: Concluding Remarks

The analysis of the literature discussed above requires one trying to draw some conclusions about the true usefulness of the *Reeler* mouse in translational studies.

At first, it may perhaps be useful to remember that, as discussed, *RELN* is causative of LIS2 and a small percentage of ADLTE, whereas only tentative associations up to now hold for the other conditions here considered (see Figure 1 and Table 1).

Remarkably, both LIS2 and ADLTE are rare diseases. Very few cases of LIS2 (around ten) so far come about in the literature (see OMIM #257320). Similarly, patients with lateral temporal epilepsy (LTE) are only about 10% of all temporal epilepsies, and the real prevalence of ADLTE, which has been up to now reported in Europe, USA, and Japan, is unknown, but it may account for about 19% of familial idiopathic focal epilepsies [250,251]. When one considers the human conditions related to the *Reln* signaling pathway, one still encounters a group of rare diseases. The actual frequency of *VLDLR*-associated cerebellar hypoplasia is unknown, but initial reports regarded not more than twenty-five affected individuals in Canada and USA [113,252], although the condition occurs worldwide, *PAFAH1B1*-associated lissencephaly is very rare as the prevalence of classic lissencephaly ranges from 11.7 to 40 per million births [120]. To date, sixty-six affected individuals and seven asymptomatic individuals with the ATTTC repeat insertion within *DAB1* have been reported in ten relatives from the south of the Iberian Peninsula, and no individuals with SCA37 from other geographic areas have been described [116]. SCA7 has a prevalence of less than 1:100,000 and accounts for about 2% of all SCAs [253].

Therefore, one must deal with the paradox of the relatively little interest for translational studies on the very conditions for which the *Reeler* mouse and/or mice with mutations of the genes of the *Reln* pathway fully meet the criteria for construct and face validity. Thus, the homozygous *Reeler* mice appear to be more interesting to the neurobiologist than to the clinician and their study will surely be still rewarding in terms of our comprehension of neurodevelopment, as the model already helped to establish that many functional and circuit features of cortical neurons are relatively independent from positional cues and cortical lamination, e.g., [179].

Very differently, the prevalence of autism in the worldwide population is around 1% [254] and that of schizophrenia is just below [221]. As the two conditions are very diffuse in the human population, there is an obvious translational interest for the heterozygous *Reeler* mouse as a model for the two disorders. However, such an interest is again paradoxical, as the validity of these mice to extract information about the human pathologies remains dubious. The first explanation for this uncertainty lies, beyond any doubt, in the substantial lack of construct validity, which is the direct consequence of the complex genetic background of autism and schizophrenia. As regarding face validity, the present survey of the literature clearly points out that there are several similarities but also dissimilarities between the human and the mouse phenotypes. Among dissimilarities, one must consider the heterogeneity of results of the behavioral experiments in mouse. Further complexity derives by the vast array of clinical symptoms in humans. Structurally, most of the imaging and post-mortem findings in humans are not specific for each of the two conditions. However, one must consider that both the human and mouse phenotype converges to indicate the cerebral cortex, hippocampus, and cerebellum as the primary foci of the pathologies and the inhibitory interneurons as major players in the context of the circuitry involved.

A serious drawback to a full validation of the heterozygous *Reeler* mouse as a model of autism and/or schizophrenia lies in the observation that the alterations so far described in mouse are very subtle in both structural, functional and neurochemical terms. The relatively low resolution of current neuroimaging procedures, and the difficulty to obtain post-mortem samples amenable for neurochemical, electrophysiological, and fine (ultra) structural analyses make it very difficult to establish whether the alterations in heterozygous *Reeler* mice have a true biological significance that goes beyond mere statistics [255,256]. In the affirmative, one could take advantage of these alterations to discover novel biomarkers that will be helpful for an earlier and more precise diagnosis in the human practice.

Author Contributions: All authors contributed to write the manuscript.

Funding: The original research work carried out at the Department of Veterinary Sciences described in this paper was funded by Local Grants of the University of Turin to LL and AM and FFABR 2017 from the Italian MIUR to CC. AG was in receipt of a Local Grant of the Catholic University of the Sacred Heart, Milano.

Conflicts of Interest: The authors declare no conflict of interest.

Abbreviations

| | |
|-------------|--|
| ACC | anterior cingulate cortex |
| ADLTE | autosomal-dominant lateral temporal epilepsy |
| ApoER2 | apolipoprotein E2 |
| ARX | aristaless-related homeobox gene |
| ASD | autism spectrum disorders |
| ATXN7 | ataxin 7 |
| CCK | cholecystokinin |
| CNS | central nervous system |
| CNTN6 | contactin 6 |
| DCX | doublecortin |
| DTI | diffusion tractography imaging |
| ETL7 | temporal lobe epilepsy-7 |
| GFP | green fluorescent protein |
| HCN | hyperpolarization-activated cyclic nucleotide-gated |
| HdEEG | high-density electroencephalography |
| ILS | isolated lissencephaly sequence |
| IQ | intelligence quotient |
| LCH | lissencephaly with cerebellar hypoplasia |
| <i>LG11</i> | leucine-rich, glioma inactivated 1 gene |
| LIS1 | lissencephaly 1 |
| LIS2 | lissencephaly 2 |
| LIS3 | lissencephaly 3 |
| LTD | long-term depression |
| LTE | lateral temporal epilepsy |
| LTP | long-term potentiation |
| MAP2 | microtubule-associated protein 2 |
| MDS | Miller-Dieker syndrome |
| MEMRI | manganese-enhanced MRI |
| NCAM2 | neural cell adhesion molecule 2 |
| PAFAH1B1 | platelet-activating factor acetylhydrolase IB subunit α |
| PDD-NOS | pervasive developmental disorder-not otherwise specified |
| PFC | prefrontal cortex |
| PPI | pre-pulse inhibition |
| PTP | post tetanic potentiation |
| PV | parvalbumin |
| <i>RELN</i> | Reelin gene (human) |
| <i>Reln</i> | Reelin gene (mouse) |
| RELN | Reelin glycoprotein (human) |
| Reln | Reelin glycoprotein (mouse) |
| ROI | region-of-interest |
| SBH | subcortical band heterotopia |
| SCA37 | spinocerebellar ataxia type 37 |
| SCA7 | spinocerebellar ataxia type 7 |
| SNP | single nucleotide polymorphism |
| SYP1 | synaptophysin 1 |
| TUBA1A | α tubulin 1A |
| VENs | von Economo neurons |
| VLDLR | very low-density lipoprotein receptor |

References

1. Andersen, T.E.; Finsen, B.; Goffinet, A.M.; Issinger, O.G.; Boldyreff, B. A reeler mutant mouse with a new, spontaneous mutation in the reelin gene. *Brain Res. Mol. Brain Res.* **2002**, *105*, 153–156. [[CrossRef](#)]
2. Tissir, F.; Goffinet, A.M. Reelin and brain development. *Nat. Rev. Neurosci.* **2003**, *4*, 496–505. [[CrossRef](#)] [[PubMed](#)]
3. D’Arcangelo, G.; Miao, G.G.; Chen, S.C.; Soares, H.D.; Morgan, J.I.; Curran, T. A protein related to extracellular matrix proteins deleted in the mouse mutant reeler. *Nature* **1995**, *374*, 719–723. [[CrossRef](#)] [[PubMed](#)]
4. Falconer, D.S. Two new mutants, ‘trembler’ and ‘reeler’, with neurological actions in the house mouse (*Mus musculus* L.). *J. Genet.* **1951**, *50*, 192–201. [[CrossRef](#)]
5. Caviness, V.S.; Rakic, P. Mechanisms of Cortical Development: A View from Mutations in Mice. *Annu. Rev. Neurosci.* **1978**, *1*, 297–326. [[CrossRef](#)]
6. Goffinet, A.M. Events governing organization of postmigratory neurons: Studies on brain development in normal and reeler mice. *Brain Res. Rev.* **1984**, *7*, 261–296. [[CrossRef](#)]
7. Folsom, T.D.; Fatemi, S.H. The involvement of Reelin in neurodevelopmental disorders. *Neuropharmacology* **2013**, *68*, 122–135. [[CrossRef](#)]
8. DeSilva, U.; D’Arcangelo, G.; Braden, V.V.; Chen, J.; Miao, G.G.; Curran, T.; Green, E.D. The human reelin gene: Isolation, sequencing, and mapping on chromosome 7. *Genome Res.* **1997**, *7*, 157–164. [[CrossRef](#)]
9. Hong, S.E.; Shugart, Y.Y.; Huang, D.T.; Shahwan, S.A.; Grant, P.E.; Hourihane, J.O.; Martin, N.D.; Walsh, C.A. Autosomal recessive lissencephaly with cerebellar hypoplasia is associated with human RELN mutations. *Nat. Genet.* **2000**, *26*, 93–96. [[CrossRef](#)]
10. Fatemi, S.H. Reelin glycoprotein in autism and schizophrenia. *Int. Rev. Neurobiol.* **2005**, *71*, 179–187.
11. Fatemi, S.H.; Stary, J.M.; Halt, A.R.; Realmuto, G.R. Dysregulation of Reelin and Bcl-2 proteins in autistic cerebellum. *J. Autism Dev. Disord.* **2001**, *31*, 529–535. [[CrossRef](#)] [[PubMed](#)]
12. Robertson, H.R.; Feng, G. Annual Research Review: Transgenic mouse models of childhood-onset psychiatric disorders. *J. Child Psychol. Psychiatry* **2011**, *52*, 442–475. [[CrossRef](#)] [[PubMed](#)]
13. Miles, J.H. Autism spectrum disorders—A genetics review. *Genet. Med.* **2011**, *13*, 278–294. [[CrossRef](#)] [[PubMed](#)]
14. Vorstman, J.A.S.; Parr, J.R.; Moreno-De-Luca, D.; Anney, R.J.L.; Nurnberger, J.I., Jr.; Hallmayer, J.F. Autism genetics: Opportunities and challenges for clinical translation. *Nat. Rev. Genet.* **2017**, *18*, 362–376. [[CrossRef](#)]
15. Geyer, M.A. Developing translational animal models for symptoms of schizophrenia or bipolar mania. *Neurotox. Res.* **2008**, *14*, 71–78. [[CrossRef](#)]
16. Chadman, K.K. Animal models for autism in 2017 and the consequential implications to drug discovery. *Exp. Opin. Drug Discov.* **2017**, *12*, 1187–1194. [[CrossRef](#)]
17. Zaki, M.; Shehab, M.; El-Aleem, A.A.; Abdel-Salam, G.; Koeller, H.B.; Ilkin, Y.; Ross, M.E.; Dobyns, W.B.; Gleeson, J.G. Identification of a novel recessive RELN mutation using a homozygous balanced reciprocal translocation. *Am. J. Med. Genet. A* **2007**, *143*, 939–944. [[CrossRef](#)]
18. Hirotsune, S.; Takahara, T.; Sasaki, N.; Hirose, K.; Yoshiki, A.; Ohashi, T.; Kusakabe, M.; Murakami, Y.; Muramatsu, M.; Watanabe, S. The reeler gene encodes a protein with an EGF-like motif expressed by pioneer neurons. *Nat. Genet.* **1995**, *10*, 77–83. [[CrossRef](#)]
19. Ogawa, M.; Miyata, T.; Nakajima, K.; Yagyu, K.; Seike, M.; Ikenaka, K.; Yamamoto, H.; Mikoshiba, K. The reeler gene-associated antigen on Cajal-Retzius neurons is a crucial molecule for laminar organization of cortical neurons. *Neuron* **1995**, *14*, 899–912. [[CrossRef](#)]
20. D’Arcangelo, G. Reelin in the years: Controlling neuronal migration and maturation in the mammalian brain. *Adv. Neurosci.* **2014**, *2014*, 597395. [[CrossRef](#)]
21. Hiesberger, T.; Trommsdorff, M.; Howell, B.W.; Goffinet, A.; Mumby, M.C.; Cooper, J.A.; Herz, J. Direct binding of Reelin to VLDL receptor and ApoE receptor 2 induces tyrosine phosphorylation of disabled-1 and modulates tau phosphorylation. *Neuron* **1999**, *24*, 481–489. [[CrossRef](#)]
22. Assadi, A.H.; Zhang, G.; Beffert, U.; McNeil, R.S.; Renfro, A.L.; Niu, S.; Quattrocchi, C.C.; Antalffy, B.A.; Sheldon, M.; Armstrong, D.D.; et al. Interaction of reelin signaling and Lis1 in brain development. *Nat. Genet.* **2003**, *35*, 270–276. [[CrossRef](#)] [[PubMed](#)]

23. Bahi-Buisson, N.; Cavallin, M. Tubulinopathies overview. In *GeneReviews®*; Adam, M.P., Ardinger, H.H., Pagon, R.A., Wallace, S.E., Eds.; University of Washington: Seattle, WA, USA, 2016.
24. Lo, N.C.; Chong, C.S.; Smith, A.C.; Dobyns, W.B.; Carrozzo, R.; Ledbetter, D.H. Point mutations and an intragenic deletion in LIS1, the lissencephaly causative gene in isolated lissencephaly sequence and Miller-Dieker syndrome. *Hum. Mol. Genet.* **1997**, *6*, 157–164.
25. Kato, M.; Dobyns, W.B. Lissencephaly and the molecular basis of neuronal migration. *Hum. Mol. Genet.* **2003**, *12*, R89–R96. [[CrossRef](#)]
26. Lecourtois, M.; Poirier, K.; Friocourt, G.; Jaglin, X.; Goldenberg, A.; Saugier-Verber, P.; Chelly, J.; Laquerriere, A. Human lissencephaly with cerebellar hypoplasia due to mutations in TUBA1A: Expansion of the foetal neuropathological phenotype. *Acta Neuropathol.* **2010**, *119*, 779–789. [[CrossRef](#)]
27. Ross, M.E.; Swanson, K.; Dobyns, W.B. Lissencephaly with cerebellar hypoplasia (LCH): A heterogeneous group of cortical malformations. *Neuropediatrics* **2001**, *32*, 256–263. [[CrossRef](#)]
28. Sergi, C.; Zoubaa, S.; Schiesser, M. Norman-Roberts syndrome: Prenatal diagnosis and autopsy findings. *Prenat. Diagn.* **2000**, *20*, 505–509. [[CrossRef](#)]
29. Badea, A.; Nicholls, P.J.; Johnson, G.A.; Wetsel, W.C. Neuroanatomical phenotypes in the reeler mouse. *Neuroimage* **2007**, *34*, 1363–1374. [[CrossRef](#)]
30. Silva, A.C.; Lee, J.H.; Wu, C.W.H.; Tucciarone, J.; Pelled, G.; Aoki, I.; Koretsky, A.P. Detection of cortical laminar architecture using manganese-enhanced MRI. *J. Neurosci. Meth.* **2008**, *167*, 246–257. [[CrossRef](#)]
31. Harsan, L.A.; David, C.; Reisert, M.; Schnell, S.; Hennig, J.; von Elverfeld, D.; Staiger, J.F. Mapping remodeling of thalamocortical projections in the living reeler mouse brain by diffusion tractography. *Proc. Natl. Acad. Sci. USA* **2013**, *110*, E1797–E1806. [[CrossRef](#)]
32. Pappas, G.D.; Kriho, V.; Liu, W.S.; Tremolizzo, L.; Lugli, G.; Larson, J. Immunocytochemical localization of reelin in the olfactory bulb of the heterozygous reeler mouse: an animal model for schizophrenia. *Neurol. Res.* **2003**, *25*, 819–830. [[CrossRef](#)] [[PubMed](#)]
33. Katsuyama, Y.; Terashima, T. Developmental anatomy of reeler mutant mouse. *Dev. Growth Differ.* **2009**, *51*, 271–286. [[CrossRef](#)] [[PubMed](#)]
34. Wyss, J.M.; Stanfield, B.B.; Cowan, W.M. Structural abnormalities in the olfactory bulb of the Reeler mouse. *Brain Res.* **1980**, *188*, 566–571. [[CrossRef](#)]
35. Marrone, M.C.; Marinelli, S.; Biamonte, F.; Keller, F.; Sgobio, C.A.; Ammassari-Teule, M.; Bernardi, G.; Mercuri, N.B. Altered cortico-striatal synaptic plasticity and related behavioural impairments in reeler mice. *Eur. J. Neurosci.* **2006**, *24*, 2061–2070. [[CrossRef](#)]
36. Cariboni, A.; Rakic, S.; Liapi, A.; Maggi, R.; Goffinet, A.; Parnavelas, J.G. Reelin provides an inhibitory signal in the migration of gonadotropin-releasing hormone neurons. *Development* **2005**, *132*, 4709–4718. [[CrossRef](#)]
37. Stanfield, B.B.; Wyss, J.M.; Cowan, W.M. The projection of the supramammillary region upon the dentate gyrus in normal and reeler mice. *Brain Res.* **1980**, *198*, 196–203. [[CrossRef](#)]
38. Baba, K.; Sakakibara, S.; Setsu, T.; Terashima, T. The superficial layers of the superior colliculus are cytoarchitecturally and myeloarchitecturally disorganized in the reelin-deficient mouse, reeler. *Brain Res.* **2007**, *1140*, 205–215. [[CrossRef](#)]
39. Terashima, T. Distribution of mesencephalic trigeminal nucleus neurons in the reeler mutant mouse. *Anat. Rec.* **1996**, *244*, 563–571. [[CrossRef](#)]
40. Nishikawa, S.; Goto, S.; Yamada, K.; Hamasaki, T.; Ushio, Y. Lack of Reelin causes malpositioning of nigral dopaminergic neurons: Evidence from comparison of normal and Reln (rl) mutant mice. *J. Comp. Neurol.* **2003**, *461*, 166–173. [[CrossRef](#)]
41. Takaoka, Y.; Setsu, T.; Masaki, K.; Yamauchi, T.; Terashima, T. Expression of reelin in the dorsal cochlear nucleus of the mouse. *Brain Res. Dev. Brain Res.* **2005**, *159*, 127–134. [[CrossRef](#)]
42. Goffinet, A.M. The embryonic development of the inferior olivary complex in normal and reeler (rlORL) mutant mice. *J. Comp. Neurol.* **1983**, *219*, 10–24. [[CrossRef](#)] [[PubMed](#)]
43. Terashima, T.; Inoue, K.; Inoue, Y.; Mikoshiba, K.; Tsukada, Y. Observations on the brainstem-spinal descending systems of normal and reeler mutant mice by the retrograde HRP method. *J. Comp. Neurol.* **1984**, *225*, 95–104. [[CrossRef](#)] [[PubMed](#)]
44. Tanaka, Y.; Okado, H.; Terashima, T. Retrograde infection of precerebellar nuclei neurons by injection of a recombinant adenovirus into the cerebellar cortex of normal and reeler mice. *Arch. Histol. Cytol.* **2007**, *70*, 51–62. [[CrossRef](#)] [[PubMed](#)]

45. Villeda, S.A.; Akopians, A.L.; Babayan, A.H.; Basbaum, A.I.; Phelps, P.E. Absence of Reelin results in altered nociception and aberrant neuronal positioning in the dorsal spinal cord. *Neuroscience* **2006**, *139*, 1385–1396. [[CrossRef](#)] [[PubMed](#)]
46. Yip, J.W.; Yip, Y.P.; Nakajima, K.; Capriotti, C. Reelin controls position of autonomic neurons in the spinal cord. *Proc. Natl. Acad. Sci. USA* **2000**, *97*, 8612–8616. [[CrossRef](#)]
47. Phelps, P.E.; Rich, R.; Dupuy-Davies, S.; Rios, Y.; Wong, T. Evidence for a cell-specific action of Reelin in the spinal cord. *Dev. Biol.* **2002**, *244*, 180–198. [[CrossRef](#)]
48. Stanfield, B.B.; Cowan, W.M. The morphology of the hippocampus and dentate gyrus in normal and reeler mice. *J. Comp. Neurol.* **1979**, *185*, 393–422. [[CrossRef](#)]
49. Pinto Lord, M.C.; Caviness, V.S., Jr. Determinants of cell shape and orientation: A comparative Golgi analysis of cell-axon interrelationships in the developing neocortex of normal and reeler mice. *J. Comp. Neurol.* **1979**, *187*, 49–69. [[CrossRef](#)]
50. Niu, S.; Yabut, O.; D’Arcangelo, G. The Reelin signaling pathway promotes dendritic spine development in hippocampal neurons. *J. Neurosci.* **2008**, *28*, 10339–10348. [[CrossRef](#)]
51. Olson, E.C.; Kim, S.; Walsh, C.A. Impaired neuronal positioning and dendritogenesis in the neocortex after cell-autonomous Dab1 suppression. *J. Neurosci.* **2006**, *26*, 1767–1775. [[CrossRef](#)]
52. Niu, S.; Renfro, A.; Quattrocchi, C.C.; Sheldon, M.; D’Arcangelo, G. Reelin promotes hippocampal dendrite development through the VLDLR/ApoER2-Dab1 pathway. *Neuron* **2004**, *41*, 71–84. [[CrossRef](#)]
53. Liu, W.S.; Pesold, C.; Rodriguez, M.A.; Carboni, G.; Auta, J.; Lacor, P.; Larson, J.; Condie, B.G.; Guidotti, A.; Costa, E. Down-regulation of dendritic spine and glutamic acid decarboxylase 67 expressions in the reelin haploinsufficient heterozygous reeler mouse. *Proc. Natl. Acad. Sci. USA* **2001**, *98*, 3477–3482. [[CrossRef](#)] [[PubMed](#)]
54. Chameau, P.; Inta, D.; Vitalis, T.; Monyer, H.; Wadman, W.J.; van Hooft, J.A. The N-terminal region of reelin regulates postnatal dendritic maturation of cortical pyramidal neurons. *Proc. Natl. Acad. Sci. USA* **2009**, *106*, 7227–7232. [[CrossRef](#)] [[PubMed](#)]
55. Manita, S.; Suzuki, T.; Homma, C.; Matsumoto, T.; Odagawa, M.; Yamada, K.; Ota, K.; Matsubara, C.; Inutsuka, A.; Sato, M.; et al. Top-Down Cortical Circuit for Accurate Sensory Perception. *Neuron* **2015**, *86*, 1304–1316. [[CrossRef](#)] [[PubMed](#)]
56. Larkum, M.E.; Petro, L.S.; Sachdev RN, S.; Muckli, L. A Perspective on cortical layering and layer-spanning neuronal elements. *Front. Neuroanat.* **2018**, *12*, 56. [[CrossRef](#)]
57. Lörincz, A.; Notomi, T.; Tamás, G.; Shigemoto, R.; Nusser, Z. Polarized and compartment-dependent distribution of HCN1 in pyramidal cell dendrites. *Nat. Neurosci.* **2002**, *5*, 1185–1193. [[CrossRef](#)]
58. Kupferman, J.V.; Basu, J.; Russo, M.J.; Guevarra, J.; Cheung, S.K.; Siegelbaum, S.A. Reelin signaling specifies the molecular identity of the pyramidal neuron distal dendritic compartment. *Cell* **2014**, *158*, 1335–1347. [[CrossRef](#)]
59. Meseke, M.; Neumuller, F.; Brunne, B.; Li, X.; Anstötz, M.; Pohlkamp, T.; Rogalla, M.M.; Herz, J.; Rune, G.M.; Bender, R.A. distal dendritic enrichment of HCN1 channels in hippocampal CA1 is promoted by estrogen, but does not require Reelin. *eNeuro* **2018**, *5*. [[CrossRef](#)]
60. Bliss, T.V.; Chung, S.H. An electrophysiological study of the hippocampus of the ‘reeler’ mutant mouse. *Nature* **1974**, *252*, 153–155. [[CrossRef](#)]
61. Silva, L.R.; Gutnick, M.J.; Connors, B.W. Laminar distribution of neuronal membrane properties in neocortex of normal and reeler mouse. *J. Neurophysiol.* **1991**, *66*, 2034–2040. [[CrossRef](#)]
62. Shah, M.M.; Hammond, R.S.; Hoffman, D.A. Dendritic ion channel trafficking and plasticity. *Trends Neurosci.* **2010**, *33*, 307–316. [[CrossRef](#)] [[PubMed](#)]
63. Chen, Y.; Beffert, U.; Ertunc, M.; Tang, T.S.; Kavalali, E.T.; Bezprozvanny, I.; Herz, J. Reelin modulates NMDA receptor activity in cortical neurons. *J. Neurosci.* **2005**, *25*, 8209–8216. [[CrossRef](#)] [[PubMed](#)]
64. Beffert, U.; Weeber, E.J.; Durudas, A.; Qiu, S.; Masiulis, I.; Sweatt, J.D.; Li, W.P.; Adelman, G.; Frotscher, M.; Hammer, R.E.; et al. Modulation of synaptic plasticity and memory by Reelin involves differential splicing of the lipoprotein receptor Apoer2. *Neuron* **2005**, *47*, 567–579. [[CrossRef](#)] [[PubMed](#)]
65. Ishida, A.; Shimazaki, K.; Terashima, T.; Kawai, N. An electrophysiological and immunohistochemical study of the hippocampus of the reeler mutant mouse. *Brain Res.* **1994**, *662*, 60–68. [[CrossRef](#)]

66. Pujadas, L.; Gruart, A.; Bosch, C.; Delgado, L.; Teixeira, C.M.; Rossi, D.; De Lecea, L.; Martinez, A.; Delgado-Garcia, J.M.; Soriano, E. Reelin regulates postnatal neurogenesis and enhances spine hypertrophy and long-term potentiation. *J. Neurosci.* **2010**, *30*, 4636–4649. [[CrossRef](#)]
67. Rogers, J.T.; Rusiana, I.; Trotter, J.; Zhao, L.; Donaldson, E.; Pak, D.T.; Babus, L.W.; Peters, M.; Banko, J.L.; Chavis, P.; et al. Reelin supplementation enhances cognitive ability, synaptic plasticity, and dendritic spine density. *Learn. Mem.* **2011**, *18*, 558–564. [[CrossRef](#)]
68. Weeber, E.J.; Beffert, U.; Jones, C.; Christian, J.M.; Forster, E.; Sweatt, J.D.; Herz, J. Reelin and ApoE receptors cooperate to enhance hippocampal synaptic plasticity and learning. *J. Biol. Chem.* **2002**, *277*, 39944–39952. [[CrossRef](#)]
69. Parnavelas, J.G. The origin and migration of cortical neurones: New vistas. *Trends Neurosci.* **2000**, *23*, 126–131. [[CrossRef](#)]
70. D’Arcangelo, G. Reelin mouse mutants as models of cortical development disorders. *Epilepsy Behav.* **2006**, *8*, 81–90. [[CrossRef](#)]
71. Caviness, V.S., Jr. Patterns of cell and fiber distribution in the neocortex of the reeler mutant mouse. *J. Comp. Neurol.* **1976**, *170*, 435–447. [[CrossRef](#)]
72. Terashima, T.; Takayama, C.; Ichikawa, R.; Inoue, Y. Dendritic arborization of large pyramidal neurons in the motor cortex of normal and reeler mutant mouse. *Okajimas Folia Anat. Jpn.* **1992**, *68*, 351–363. [[CrossRef](#)] [[PubMed](#)]
73. Landrieu, P.; Goffinet, A. Inverted pyramidal neurons and their axons in the neocortex of reeler mutant mice. *Cell Tissue Res.* **1981**, *218*, 293–301. [[CrossRef](#)] [[PubMed](#)]
74. Terashima, T.; Inoue, K.; Inoue, Y.; Mikoshiba, K.; Tsukada, Y. Distribution and morphology of corticospinal tract neurons in reeler mouse cortex by the retrograde HRP method. *J. Comp. Neurol.* **1983**, *218*, 314–326. [[CrossRef](#)] [[PubMed](#)]
75. Markram, H.; Toledo-Rodriguez, M.; Wang, Y.; Gupta, A.; Silberberg, G.; Wu, C. Interneurons of the neocortical inhibitory system. *Nat. Rev. Neurosci.* **2004**, *5*, 793–807. [[CrossRef](#)] [[PubMed](#)]
76. Yabut, O.; Renfro, A.; Niu, S.; Swann, J.W.; Marin, O.; D’Arcangelo, G. Abnormal laminar position and dendrite development of interneurons in the reeler forebrain. *Brain Res.* **2007**, *1140*, 75–83. [[CrossRef](#)]
77. Hevner, R.F.; Daza, R.A.; Englund, C.; Kohtz, J.; Fink, A. Postnatal shifts of interneuron position in the neocortex of normal and reeler mice: Evidence for inward radial migration. *Neuroscience* **2004**, *124*, 605–618. [[CrossRef](#)]
78. Pla, R.; Borrell, V.; Flames, N.; Marin, O. Layer acquisition by cortical GABAergic interneurons is independent of Reelin signaling. *J. Neurosci.* **2006**, *26*, 6924–6934. [[CrossRef](#)]
79. Hammond, V.; So, E.; Gunnarsen, J.; Valcanis, H.; Kalloniatis, M.; Tan, S.S. Layer positioning of late-born cortical interneurons is dependent on Reelin but not p35 signaling. *J. Neurosci.* **2006**, *26*, 1646–1655. [[CrossRef](#)]
80. Lakoma, J.; Garcia-Alonso, L.; Luque, J.M. Reelin sets the pace of neocortical neurogenesis. *Development* **2011**, *138*, 5223–5234. [[CrossRef](#)]
81. Nishikawa, S.; Goto, S.; Hamasaki, T.; Yamada, K.; Ushio, Y. Involvement of reelin and Cajal-Retzius cells in the developmental formation of vertical columnar structures in the cerebral cortex: Evidence from the study of mouse presubicular cortex. *Cereb. Cortex* **2002**, *12*, 1024–1030. [[CrossRef](#)]
82. Nishibe, M.; Katsuyama, Y.; Yamashita, T. Developmental abnormality contributes to cortex-dependent motor impairments and higher intracortical current requirement in the reeler homozygous mutants. *Brain Struct. Funct.* **2018**, *223*, 2575–2587. [[CrossRef](#)] [[PubMed](#)]
83. Simmons, P.A.; Lemmon, V.; Pearlman, A.L. Afferent and efferent connections of the striate and extrastriate visual cortex of the normal and reeler mouse. *J. Comp. Neurol.* **1982**, *211*, 295–308. [[CrossRef](#)] [[PubMed](#)]
84. Wagener, R.J.; David, C.; Zhao, S.; Haas, C.A.; Staiger, J.F. The somatosensory cortex of reeler mutant mice shows absent layering but intact formation and behavioral activation of columnar somatotopic maps. *J. Neurosci.* **2010**, *30*, 15700–15709. [[CrossRef](#)] [[PubMed](#)]
85. Pielecka-Fortuna, J.; Wagener, R.J.; Martens, A.K.; Goetze, B.; Schmidt, K.F.; Staiger, J.F.; Lowel, S. The disorganized visual cortex in reelin-deficient mice is functional and allows for enhanced plasticity. *Brain Struct. Funct.* **2015**, *220*, 3449–3467. [[CrossRef](#)]
86. Guy, J.; Wagener, R.J.; Mock, M.; Staiger, J.F. persistence of functional sensory maps in the absence of cortical layers in the somatosensory cortex of Reeler mice. *Cereb. Cortex* **2015**, *25*, 2517–2528. [[CrossRef](#)]

87. Prume, M.; Rollenhagen, A.; Lubke, J.H.R. Structural and synaptic organization of the adult reeler mouse somatosensory neocortex: A comparative fine-scale electron microscopic study of Reeler with wild type mice. *Front. Neuroanat.* **2018**, *12*, 80. [[CrossRef](#)]
88. Grossberg, S. Towards a unified theory of neocortex: Laminar cortical circuits for vision and cognition. *Prog. Brain Res.* **2007**, *165*, 79–104.
89. D'Souza, R.D.; Burkhalter, A.A. Laminar Organization for Selective Cortico-Cortical Communication. *Front. Neuroanat.* **2017**, *11*, 71. [[CrossRef](#)]
90. Guy, J.; Staiger, J.F. The Functioning of a Cortex without Layers. *Front. Neuroanat.* **2017**, *11*, 54. [[CrossRef](#)]
91. Mikoshiba, K.; Nagaike, K.; Kohsaka, S.; Takamatsu, K.; Aoki, E.; Tsukada, Y. Developmental studies on the cerebellum from reeler mutant mouse in vivo and in vitro. *Dev. Biol.* **1980**, *79*, 64–80. [[CrossRef](#)]
92. Altman, J.; Bayer, S.A. *Development of the Cerebellar System in Relation to Its Evolution, Structure and Functions*; CRC Press: Boca Raton, FL, USA, 1997.
93. Cocito, C.; Merighi, A.; Giacobini, M.; Lossi, L. alterations of cell proliferation and apoptosis in the hypoplastic Reeler cerebellum. *Front. Cell. Neurosci.* **2016**, *10*, 141. [[CrossRef](#)] [[PubMed](#)]
94. Castagna, C.; Merighi, A.; Lossi, L. Cell death and neurodegeneration in the postnatal development of cerebellar vermis in normal and Reeler mice. *Ann. Anat.* **2016**, *207*, 76–90. [[CrossRef](#)] [[PubMed](#)]
95. Mariani, J.; Crepel, F.; Mikoshiba, K.; Changeux, J.P.; Sotelo, C. Anatomical, physiological and biochemical studies of the cerebellum from Reeler mutant mouse. *Philos. Trans. R. Soc. B* **1977**, *281*, 1–28. [[CrossRef](#)] [[PubMed](#)]
96. Heckroth, J.A.; Goldowitz, D.; Eisenman, L.M. Purkinje cell reduction in the reeler mutant mouse: A quantitative immunohistochemical study. *J. Comp. Neurol.* **1989**, *279*, 546–555. [[CrossRef](#)]
97. Yuasa, S.; Kitoh, J.; Oda, S.; Kawamura, K. Obstructed migration of Purkinje cells in the developing cerebellum of the reeler mutant mouse. *Anat. Embryol.* **1993**, *188*, 317–329. [[CrossRef](#)]
98. Castagna, C.; Aimar, P.; Alasia, S.; Lossi, L. Post-natal development of the Reeler mouse cerebellum: An ultrastructural study. *Ann. Anat.* **2014**, *196*, 224–235. [[CrossRef](#)]
99. Mariani, J. Extent of multiple innervation of Purkinje cells by climbing fibers in the olivocerebellar system of weaver, reeler, and staggerer mutant mice. *J. Neurobiol.* **1982**, *13*, 119–126. [[CrossRef](#)]
100. Terashima, T.; Inoue, K.; Inoue, Y.; Mikoshiba, K.; Tsukada, Y. Observations on Golgi epithelial cells and granule cells in the cerebellum of the reeler mutant mouse. *Brain Res.* **1985**, *350*, 103–112. [[CrossRef](#)]
101. Keays, D.A.; Tian, G.; Poirier, K.; Huang, G.J.; Siebold, C.; Cleak, J.; Oliver, P.L.; Fray, M.; Harvey, R.J.; Molnár, Z.; et al. Mutations in α tubulin cause abnormal neuronal migration in mice and lissencephaly in humans. *Cell* **2007**, *128*, 45–57. [[CrossRef](#)]
102. Bahi-Buisson, N.; Poirier, K.; Fourniol, F.; Saillour, Y.; Valence, S.; Lebrun, N.; Hully, M.; Bianco, C.F.; Boddaert, N.; Elie, C.; et al. The wide spectrum of tubulinopathies: What are the key features for the diagnosis? *Brain* **2014**, *137*, 1676–1700. [[CrossRef](#)]
103. Aiken, J.; Buscaglia, G.; Bates, E.A.; Moore, J.K. The α -tubulin gene TUBA1A in brain development: A key ingredient in the neuronal isotype blend. *J. Dev. Biol.* **2017**, *5*, 8. [[CrossRef](#)] [[PubMed](#)]
104. Goncalves, F.G.; Freddi, T.A.L.; Taranath, A.; Lakshmanan, R.; Goetti, R.; Feltrin, F.S.; Mankad, K.; Teixeira, S.R.; Hanagandi, P.B.; Arrigoni, F. Tubulinopathies. *Top. Magn. Reson. Imaging* **2018**, *27*, 395–408. [[CrossRef](#)] [[PubMed](#)]
105. Romaniello, R.; Arrigoni, F.; Fry, A.E.; Bassi, M.T.; Rees, M.I.; Borgatti, R.; Pilz, D.T.; Cushion, T.D. Tubulin genes and malformations of cortical development. *Eur. J. Med. Genet.* **2018**, *61*, 744–754. [[CrossRef](#)] [[PubMed](#)]
106. Dazzo, E.; Fanciulli, M.; Serioli, E.; Minervini, G.; Pulitano, P.; Binelli, S.; Di, B.C.; Luisi, C.; Pasini, E.; Striano, S.; et al. Heterozygous reelin mutations cause autosomal-dominant lateral temporal epilepsy. *Am. J. Hum. Genet.* **2015**, *96*, 992–1000. [[CrossRef](#)]
107. Michelucci, R.; Pulitano, P.; Di Bonaventura, C.; Binelli, S.; Luisi, C.; Pasini, E.; Striano, S.; Striano, P.; Coppola, G.; La Neve, A.; et al. The clinical phenotype of autosomal dominant lateral temporal lobe epilepsy related to reelin mutations. *Epilepsy Behav.* **2017**, *68*, 103–107. [[CrossRef](#)]
108. Ceská, K.; Aulická, Š.; Horák, O.; Danhofer, P.; Říha, P.; Mareček, R.; Šenkyřík, J.; Rektor, I.; Brázdil, M.; Oslejsková, H. Autosomal dominant temporal lobe epilepsy associated with heterozygous reelin mutation: 3 T brain MRI study with advanced neuroimaging methods. *Epilepsy Behav. Case Rep.* **2019**, *11*, 39–42. [[CrossRef](#)]

109. Hwang, E.; Brown, R.E.; Kocsis, B.; Kim, T.; McKenna, J.T.; McNally, J.M.; Han, H.B.; Choi, J.H. Optogenetic stimulation of basal forebrain parvalbumin neurons modulates the cortical topography of auditory steady-state responses. *Brain Struct. Funct.* **2019**, *224*, 1505–1518. [[CrossRef](#)]
110. Ammassari-Teule, M.; Sgobio, C.; Biamonte, F.; Marrone, C.; Mercuri, N.B.; Keller, F. Reelin haploinsufficiency reduces the density of PV+neurons in circumscribed regions of the striatum and selectively alters striatal-based behaviors. *Psychopharmacology* **2009**, *204*, 511–521. [[CrossRef](#)]
111. Nullmeier, S.; Panther, P.; Dobrowolny, H.; Frotscher, M.; Zhao, S.; Schwegler, H.; Wolf, R. Region-specific alteration of GABAergic markers in the brain of heterozygous reeler mice. *Eur. J. Neurosci.* **2011**, *33*, 689–698. [[CrossRef](#)]
112. Ding, L.; Satish, S.; Zhou, C.; Gallagher, M.J. Cortical activation in generalized seizures. *Epilepsia* **2019**, *60*, 1932–1941. [[CrossRef](#)]
113. Boycott, K.M.; Bonnemann, C.; Herz, J.; Neuert, S.; Beaulieu, C.; Scott, J.N.; Venkatasubramanian, A.; Parboosingh, J.S. Mutations in VLDLR as a cause for autosomal recessive cerebellar ataxia with mental retardation (dysequilibrium syndrome). *J. Child Neurol.* **2009**, *24*, 1310–1315. [[CrossRef](#)] [[PubMed](#)]
114. Trommsdorff, M.; Gotthardt, M.; Hiesberger, T.; Shelton, J.; Stockinger, W.; Nimpf, J.; Hammer, R.E.; Richardson, J.A.; Herz, J. Reeler/Disabled-like disruption of neuronal migration in knockout mice lacking the VLDL receptor and ApoE receptor 2. *Cell* **1999**, *97*, 689–701. [[CrossRef](#)]
115. Korwek, K.M.; Trotter, J.H.; LaDu, M.J.; Sullivan, P.M.; Weeber, E.J. ApoE isoform-dependent changes in hippocampal synaptic function. *Mol. Neurodegener.* **2009**, *4*, 21. [[CrossRef](#)] [[PubMed](#)]
116. Matilla-Dueñas, A.; Volpini, V. Spinocerebellar ataxia type 37. In *GeneReviews®*; Adam, M.P., Ardinger, H.H., Pagon, R.A., Wallace, S.E., Eds.; University of Washington: Seattle, WA, USA, 2019.
117. Serrano-Munuera, C.; Corral-Juan, M.; Stevanin, G.; San Nicolás, H.; Roig, C.; Corral, J.; Campos, B.; De Jorge, L.; Morcillo-Suárez, C.; Navarro, A.; et al. New subtype of spinocerebellar ataxia with altered vertical eye movements mapping to chromosome 1p32 subtype of SCA with altered vertical eye movements. *JAMA Neurol.* **2013**, *70*, 764–771. [[CrossRef](#)] [[PubMed](#)]
118. Seixas, A.I.; Loureiro, J.R.; Costa, C.; Ordóñez-Ugalde, A.S.; Marcelino, H.; Oliveira, C.L.; Loureiro, J.L.; Dhingra, A.; Brandão, E.; Cruz, V.T.; et al. A Pentanucleotide ATTTTC Repeat Insertion in the Non-coding Region of DAB1, Mapping to SCA37, Causes Spinocerebellar Ataxia. *Am. J. Hum. Genet.* **2017**, *101*, 87–103. [[CrossRef](#)] [[PubMed](#)]
119. Ware, M.L.; Fox, J.W.; González, J.L.; Davis, N.M.; De Rouvroit, C.L.; Russo, C.J.; Chua, S.C.; Goffinet, A.M.; Walsh, C.A. Aberrant splicing of a mouse disabled homolog, mdab1, in the scrambler Mouse. *Neuron* **1997**, *19*, 239–249. [[CrossRef](#)]
120. Dobyans, W.B.; Das, S. PFAH1B1-Associated Lissencephaly/Subcortical Band Heterotopia. In *GeneReviews®*; Adam, M.P., Ardinger, H.H., Pagon, R.A., Wallace, S.E., Eds.; University of Washington: Seattle, WA, USA, 2014.
121. Katayama, K.I.; Hayashi, K.; Inoue, S.; Sakaguchi, K.; Nakajima, K. Enhanced expression of Pafah1b1 causes over-migration of cerebral cortical neurons into the marginal zone. *Brain Struct. Funct.* **2017**, *222*, 4283–4291. [[CrossRef](#)]
122. Hunt, R.F.; Dinday, M.T.; Hindle-Katel, W.; Baraban, S.C. LIS1 Deficiency Promotes Dysfunctional synaptic integration of granule cells generated in the developing and adult dentate gyrus. *J. Neurosci.* **2012**, *32*, 12862–12875. [[CrossRef](#)]
123. Zhang, G.; Assadi, A.H.; McNeil, R.S.; Beffert, U.; Wynshaw-Boris, A.; Herz, J.; Clark, G.D.; D’Arcangelo, G. The Pafah1b complex interacts with the Reelin receptor VLDLR. *PLoS ONE* **2007**, *2*, e252. [[CrossRef](#)]
124. Enevoldson, T.P.; Sanders, M.D.; Harding, A.E. Autosomal dominant cerebellar ataxia with pigmentary macular dystrophy. A clinical and genetic study of eight families. *Brain* **1994**, *117*, 445–460. [[CrossRef](#)]
125. McCullough, S.D.; Xu, X.; Dent, S.Y.; Bekiranov, S.; Roeder, R.G.; Grant, P.A. Reelin is a target of polyglutamine expanded ataxin-7 in human spinocerebellar ataxia type 7 (SCA7) astrocytes. *Proc. Natl. Acad. Sci. USA* **2012**, *109*, 21319–21324. [[CrossRef](#)] [[PubMed](#)]
126. Lammert, D.B.; Howell, B.W. RELN Mutations in Autism Spectrum Disorder. *Front. Cell Neurosci.* **2016**, *10*, 84. [[CrossRef](#)] [[PubMed](#)]
127. Persico, A.M.; D’Agruma, L.; Maiorano, N.; Totaro, A.; Militerni, R.; Bravaccio, C.; Wassink, T.H.; Schneider, C.; Melmed, R.; Trillo, S.; et al. Reelin gene alleles and haplotypes as a factor predisposing to autistic disorder. *Mol. Psychiatry* **2001**, *6*, 150–159. [[CrossRef](#)] [[PubMed](#)]

128. Zhang, H.; Liu, X.; Zhang, C.; Mundo, E.; Macciardi, F.; Grayson, D.R.; Guidotti, A.R.; Holden, J.J.A. Reelin gene alleles and susceptibility to autism spectrum disorders. *Mol. Psychiatry* **2002**, *7*, 1012–1017. [[CrossRef](#)] [[PubMed](#)]
129. Holt, R.; Barnby, G.; Maestrini, E.; Bacchelli, E.; Brocklebank, D.; Sousa, I.S.; Mulder, E.J.; Kantojärvi, K.; Järvelä, I.; Klauck, S.M.; et al. Linkage and candidate gene studies of autism spectrum disorders in European populations. *Eur. J. Hum. Genet.* **2010**, *18*, 1013–1019. [[CrossRef](#)] [[PubMed](#)]
130. Devlin, B.; Bennett, P.; Dawson, G.; Figlewicz, D.A.; Grigorenko, E.L.; McMahon, W.; Minshew, N.; Pauls, D.; Smith, M.; Spence, M.A.; et al. Alleles of a reelin CGG repeat do not convey liability to autism in a sample from the CPEA network. *Am. J. Med. Genet.* **2004**, *126*, 46–50. [[CrossRef](#)]
131. Bonora, E.; Beyer, K.S.; Lamb, J.A.; Parr, J.R.; Klauck, S.M.; Benner, A.; Paolucci, M.; Abbott, A.; Ragoussis, I.; Poustka, A.; et al. Analysis of reelin as a candidate gene for autism. *Mol. Psychiatry* **2003**, *8*, 885–892. [[CrossRef](#)]
132. Wang, Z.; Hong, Y.; Zou, L.; Zhong, R.; Zhu, B.; Shen, N.; Chen, W.; Lou, J.; Ke, J.; Zhang, T.; et al. Reelin gene variants and risk of autism spectrum disorders: An integrated meta-analysis. *Am. J. Med. Genet.* **2014**, *165*, 192–200. [[CrossRef](#)]
133. Parihar, R.; Ganesh, S. Autism genes: The continuum that connects us all. *J. Genet.* **2016**, *95*, 481–483. [[CrossRef](#)]
134. De Rubeis, S.; He, X.; Goldberg, A.P.; Poultney, C.S.; Samocha, K.; Ercument Cicek, A.; Kou, Y.; Liu, L.; Fromer, M.; Walker, S.; et al. Synaptic, transcriptional and chromatin genes disrupted in autism. *Nature* **2014**, *515*, 209–215. [[CrossRef](#)]
135. Neale, B.M.; Kou, Y.; Liu, L.; Ma'ayan, A.; Samocha, K.E.; Sabo, A.; Lin, C.F.; Stevens, C.; Wang, L.S.; Makarov, V.; et al. Patterns and rates of exonic de novo mutations in autism spectrum disorders. *Nature* **2012**, *485*, 242–245. [[CrossRef](#)] [[PubMed](#)]
136. Iossifov, I.; O'Roak, B.J.; Sanders, S.J.; Ronemus, M.; Krumm, N.; Levy, D.; Stessman, H.A.; Witherspoon, K.T.; Vives, L.; Patterson, K.E.; et al. The contribution of de novo coding mutations to autism spectrum disorder. *Nature* **2014**, *515*, 216–221. [[CrossRef](#)] [[PubMed](#)]
137. Gaugler, T.; Klei, L.; Sanders, S.J.; Bodea, C.A.; Goldberg, A.P.; Lee, A.B.; Mahajan, M.; Manaa, D.; Pawitan, Y.; Reichert, J.; et al. Most genetic risk for autism resides with common variation. *Nat. Genet.* **2014**, *46*, 881–885. [[CrossRef](#)] [[PubMed](#)]
138. Fatemi, S.H. Reelin mutations in mouse and man: From reeler mouse to schizophrenia, mood disorders, autism and lissencephaly. *Mol. Psychiatry* **2001**, *6*, 129–133. [[CrossRef](#)]
139. Ecker, C. The neuroanatomy of autism spectrum disorder: An overview of structural neuroimaging findings and their translatability to the clinical setting. *Autism* **2017**, *21*, 18–28. [[CrossRef](#)]
140. Lange, N.; Travers, B.G.; Bigler, E.D.; Prigge, M.B.; Froehlich, A.L.; Nielsen, J.A.; Cariello, A.N.; Zielinski, B.A.; Anderson, J.S.; Fletcher, P.T.; et al. Longitudinal volumetric brain changes in autism spectrum disorder ages 6–35 years. *Autism Res.* **2015**, *8*, 82–93. [[CrossRef](#)]
141. Shen, M.D.; Nordahl, C.W.; Young, G.S.; Wootton-Gorges, S.L.; Lee, A.; Liston, S.E.; Harrington, K.R.; Ozonoff, S.; Amaral, D.G. Early brain enlargement and elevated extra-axial fluid in infants who develop autism spectrum disorder. *Brain* **2013**, *136*, 2825–2835. [[CrossRef](#)]
142. Schumann, C.M.; Bloss, C.S.; Barnes, C.C.; Wideman, G.M.; Carper, R.A.; Akshoomoff, N.; Pierce, K.; Hagler, D.; Schork, N.; Lord, C.; et al. Longitudinal magnetic resonance imaging study of cortical development through early childhood in autism. *J. Neurosci.* **2010**, *30*, 4419–4427. [[CrossRef](#)]
143. Hazlett, H.C.; Poe, M.D.; Gerig, G.; Styner, M.; Chappell, C.; Smith, R.G.; Vachet, C.; Piven, J. Early brain overgrowth in autism associated with an increase in cortical surface area before age 2 years. *Arch. Gen. Psychiatry* **2011**, *68*, 467–476. [[CrossRef](#)]
144. Minshew, N.J.; Sweeney, J.A.; Bauman, M.L.; Webb, S.J. Neurologic aspects of autism. In *Handbook of Autism and Pervasive Developmental Disorders*; Volkmar, F.R., Paul, R., Klin, A., Cohen, D., Eds.; John Wiley & Sons, Inc.: Hoboken, NJ, USA, 2005; pp. 473–514. [[CrossRef](#)]
145. Courchesne, E.; Yeung-Courchesne, R.; Hesselink, J.R.; Jernigan, T.L. Hypoplasia of cerebellar vermal lobules VI and VII in autism. *N. Engl. J. Med.* **1988**, *318*, 1349–1354. [[CrossRef](#)]
146. Courchesne, E.; Saitoh, O.; Townsend, J.; Yeung-Courchesne, R.; Press, G.; Lincoln, A.; Haas, R.; Schreibman, L. Cerebellar hypoplasia and hyperplasia in infantile autism. *Lancet* **1994**, *343*, 63–64. [[CrossRef](#)]

147. Scott, J.A.; Schumann, C.M.; Goodlin-Jones, B.L.; Amaral, D.G. A comprehensive volumetric analysis of the cerebellum in children and adolescents with autism spectrum disorder. *Autism Res.* **2009**, *2*, 246–257. [[CrossRef](#)] [[PubMed](#)]
148. Piven, J.; Saliba, K.; Bailey, J.; Arndt, S. An MRI study of autism: The cerebellum revisited. *Neurology* **1997**, *49*, 546–551. [[CrossRef](#)] [[PubMed](#)]
149. Lucibello, S.; Verdolotti, T.; Giordano, F.M.; Lapenta, L.; Infante, A.; Piludu, F.; Tartaglione, T.; Chieffo, D.; Colosimo, C.; Mercuri, E.; et al. Brain morphometry of preschool age children affected by autism spectrum disorder: Correlation with clinical findings. *Clin. Anat.* **2019**, *32*, 143–150. [[CrossRef](#)] [[PubMed](#)]
150. Oguro-Ando, A.; Zuko, A.; Kleijer, K.T.E.; Burbach, J.P.H. A current view on contactin-4,-5, and-6: Implications in neurodevelopmental disorders. *Mol. Cell. Neurosci.* **2017**, *81*, 72–83. [[CrossRef](#)] [[PubMed](#)]
151. Kemper, T.L.; Bauman, M.L. The contribution of neuropathologic studies to the understanding of autism. *Neurol. Clin.* **1993**, *11*, 175–187. [[CrossRef](#)]
152. Amaral, D.G.; Schumann, C.M.; Nordahl, C.W. Neuroanatomy of autism. *Trends Neurosci.* **2008**, *31*, 137–145. [[CrossRef](#)]
153. Varghese, M.; Keshav, N.; Jacot-Descombes, S.; Warda, T.; Wicinski, B.; Dickstein, D.L.; Harony-Nicolas, H.; De Rubeis, S.; Drapeau, E.; Buxbaum, J.D.; et al. Autism spectrum disorder: Neuropathology and animal models. *Acta Neuropathol.* **2017**, *134*, 537–566. [[CrossRef](#)]
154. Wegiel, J.; Kuchna, I.; Nowicki, K.; Imaki, H.; Wegiel, J.; Marchi, E.; Ma, S.Y.; Chauhan, A.; Chauhan, V.; Bobrowicz, T.W.; et al. The neuropathology of autism: Defects of neurogenesis and neuronal migration, and dysplastic changes. *Acta Neuropathol.* **2010**, *119*, 755–770. [[CrossRef](#)]
155. Wegiel, J.; Flory, M.; Kuchna, I.; Nowicki, K.; Ma, S.Y.; Imaki, H.; Wegiel, J.; Frackowiak, J.; Kolecka, B.M.; Wierzba-Bobrowicz, T.; et al. Neuronal nucleus and cytoplasm volume deficit in children with autism and volume increase in adolescents and adults. *Acta Neuropathol. Commun.* **2015**, *3*, 2. [[CrossRef](#)]
156. Casanova, M.F. Neuropathological and genetic findings in autism: The significance of a putative minicolumnopathy. *Neuroscientist* **2006**, *12*, 435–441. [[CrossRef](#)] [[PubMed](#)]
157. Mukaetova-Ladinska, E.B.; Arnold, H.; Jaros, E.; Perry, R.; Perry, E. Depletion of MAP2 expression and laminar cytoarchitectonic changes in dorsolateral prefrontal cortex in adult autistic individuals. *Neuropathol. Appl. Neurobiol.* **2004**, *30*, 615–623. [[CrossRef](#)] [[PubMed](#)]
158. Raymond, G.V.; Bauman, M.L.; Kemper, T.L. Hippocampus in autism: A Golgi analysis. *Acta Neuropathol.* **1996**, *91*, 117–119. [[CrossRef](#)] [[PubMed](#)]
159. Hutsler, J.J.; Zhang, H. Increased dendritic spine densities on cortical projection neurons in autism spectrum disorders. *Brain Res.* **2010**, *1309*, 83–94. [[CrossRef](#)] [[PubMed](#)]
160. Camacho, J.; Ejaz, E.; Ariza, J.; Noctor, S.C.; Martínez-Cerdeño, V.N. RELN-expressing neuron density in layer I of the superior temporal lobe is similar in human brains with autism and in age-matched controls. *Neurosci. Lett.* **2014**, *579*, 163–167. [[CrossRef](#)]
161. Courchesne, E.; Mouton, P.R.; Calhoun, M.E.; Semendeferi, K.; Ahrens-Barbeau, C.; Hallet, M.J.; Barnes, C.C.; Pierce, K. Neuron number and size in prefrontal cortex of children with autism. *JAMA* **2011**, *306*, 2001–2010. [[CrossRef](#)]
162. Hashemi, E.; Ariza, J.; Rogers, H.; Noctor, S.C.; Martínez-Cerdeño, V.N. The number of parvalbumin-expressing interneurons is decreased in the prefrontal cortex in autism. *Cereb. Cortex* **2017**, *27*, 1931–1943.
163. Jacot-Descombes, S.; Uppal, N.; Wicinski, B.; Santos, M.; Schmeidler, J.; Giannakopoulos, P.; Heinsein, H.; Schmitz, C.; Hof, P.R. Decreased pyramidal neuron size in Brodmann areas 44 and 45 in patients with autism. *Acta Neuropathol.* **2012**, *124*, 67–79. [[CrossRef](#)]
164. Zhubi, A.; Chen, Y.; Guidotti, A.; Grayson, D.R. Epigenetic regulation of RELN and GAD1 in the frontal cortex (FC) of autism spectrum disorder (ASD) subjects. *Int. J. Dev. Neurosci.* **2017**, *62*, 63–72. [[CrossRef](#)]
165. Van Kooten, I.A.J.; Palmen, S.J.M.C.; Von Cappeln, P.; Steinbusch, H.W.M.; Korr, H.; Heinsen, H.; Hof, P.R.; Van Engeland, H.; Schmitz, C. Neurons in the fusiform gyrus are fewer and smaller in autism. *Brain* **2008**, *131*, 987–999. [[CrossRef](#)]
166. Oblak, A.L.; Rosene, D.L.; Kemper, T.L.; Bauman, M.L.; Blatt, G.J. Altered posterior cingulate cortical cytoarchitecture, but normal density of neurons and interneurons in the posterior cingulate cortex and fusiform gyrus in autism. *Autism Res.* **2011**, *4*, 200–211. [[CrossRef](#)] [[PubMed](#)]

167. Kennedy, D.P.; Semendeferi, K.; Courchesne, E. No reduction of spindle neuron number in frontoinsular cortex in autism. *Brain Cogn.* **2007**, *64*, 124–129. [[CrossRef](#)] [[PubMed](#)]
168. Allman, J.M.; Watson, K.K.; Tetreault, N.A.; Hakeem, A.Y. Intuition and autism: A possible role for Von Economo neurons. *Trends Cogn. Sci.* **2005**, *9*, 367–373. [[CrossRef](#)] [[PubMed](#)]
169. Santos, M.; Uppal, N.; Butti, C.; Wicinski, B.; Schmeidler, J.; Giannakopoulos, P.; Heinsen, H.; Schmitz, C.; Hof, P.R. Von Economo neurons in autism: A stereologic study of the frontoinsular cortex in children. *Brain Res.* **2011**, *1380*, 206–217. [[CrossRef](#)] [[PubMed](#)]
170. Simms, M.L.; Kemper, T.L.; Timbie, C.M.; Bauman, M.L.; Blatt, G.J. The anterior cingulate cortex in autism: Heterogeneity of qualitative and quantitative cytoarchitectonic features suggests possible subgroups. *Acta Neuropathol.* **2009**, *118*, 673–684. [[CrossRef](#)] [[PubMed](#)]
171. Uppal, N.; Wicinski, B.; Buxbaum, J.D.; Heinsen, H.; Schmitz, C.; Hof, P.R. Neuropathology of the Anterior Midcingulate Cortex in Young Children with Autism. *J. Neuropathol. Exp. Neurol.* **2014**, *73*, 891–902. [[CrossRef](#)] [[PubMed](#)]
172. Weidenheim, K.M.; Goodman, L.; Dickson, D.W.; Gillberg, C.; Råstam, M.; Rapin, I. Etiology and Pathophysiology of Autistic Behavior: Clues from Two Cases with an Unusual Variant of Neuroaxonal Dystrophy. *J. Child Neurol.* **2001**, *16*, 809–819. [[CrossRef](#)]
173. Hussman, J.P.; Chung, R.H.; Griswold, A.J.; Jaworski, J.M.; Salyakina, D.; Ma, D.; Konidari, I.; Whitehead, P.L.; Vance, J.M.; Martin, E.R.; et al. A noise-reduction GWAS analysis implicates altered regulation of neurite outgrowth and guidance in autism. *Mol. Autism* **2011**, *2*, 1. [[CrossRef](#)]
174. Ichinohe, N.; Knight, A.; Ogawa, M.; Ohshima, T.; Mikoshiba, K.; Yoshihara, Y.; Terashima, T.; Rockland, K.S. Unusual Patch–Matrix Organization in the Retrosplenial Cortex of the Reeler Mouse and *Shaking Rat Kawasaki*. *Cereb. Cortex* **2007**, *18*, 1125–1138. [[CrossRef](#)]
175. Ichinohe, N. Small-Scale Module of the Rat Granular retrosplenial cortex: An example of the minicolumn-like structure of the cerebral cortex. *Front. Neuroanat.* **2012**, *5*, 69. [[CrossRef](#)]
176. Lui, J.; Hansen, D.; Kriegstein, A. Development and Evolution of the Human Neocortex. *Cell* **2011**, *146*, 18–36. [[CrossRef](#)] [[PubMed](#)]
177. Romano, E.; Fuso, A.; Laviola, G. Nicotine restores Wt-like levels of reelin and GAD67 gene expression in brain of heterozygous reeler mice. *Neurotox. Res.* **2013**, *24*, 205–215. [[CrossRef](#)] [[PubMed](#)]
178. Bailey, A.; Luthert, P.; Dean, A.; Harding, B.; Janota, I.; Montgomery, M.; Rutter, M.; Lantos, P. A clinicopathological study of autism. *Brain* **1998**, *121*, 889–905. [[CrossRef](#)] [[PubMed](#)]
179. Lawrence, Y.A.; Kemper, T.L.; Bauman, M.L.; Blatt, G.J. Parvalbumin-, calbindin-, and calretinin-immunoreactive hippocampal interneuron density in autism. *Acta Neurol. Scand.* **2010**, *121*, 99–108. [[CrossRef](#)] [[PubMed](#)]
180. Rogers, J.T.; Zhao, L.; Trotter, J.H.; Rusiana, I.; Peters, M.M.; Li, Q.; Donaldson, E.; Banko, J.L.; Keenoy, K.E.; Rebeck, G.W.; et al. Reelin supplementation recovers sensorimotor gating, synaptic plasticity and associative learning deficits in the heterozygous reeler mouse. *J. Psychopharmacol.* **2013**, *27*, 386–395. [[CrossRef](#)]
181. Qiu, S.; Zhao, L.F.; Korwek, K.M.; Weeber, E.J. Differential Reelin-Induced Enhancement of NMDA and AMPA Receptor Activity in the Adult Hippocampus. *J. Neurosci.* **2006**, *26*, 12943. [[CrossRef](#)]
182. Qiu, S.; Korwek, K.M.; Pratt-Davis, A.R.; Peters, M.; Bergman, M.Y.; Weeber, E.J. Cognitive disruption and altered hippocampus synaptic function in Reelin haploinsufficient mice. *Neurobiol. Learn. Mem.* **2006**, *85*, 228–242. [[CrossRef](#)]
183. Hellwig, S.; Hack, I.; Kowalski, J.; Brunne, B.; Jarowyj, J.; Unger, A.; Bock, H.H.; Junghans, D.; Frotscher, M. Role for Reelin in neurotransmitter release. *J. Neurosci.* **2011**, *31*, 2352–2360. [[CrossRef](#)]
184. Bauman, M.; Kemper, T.L. Histoanatomic observations of the brain in early infantile autism. *Neurology* **1985**, *35*, 866–874. [[CrossRef](#)]
185. Schumann, C.M.; Amaral, D.G. Stereological Analysis of Amygdala Neuron Number in Autism. *J. Neurosci.* **2006**, *26*, 7674–7679. [[CrossRef](#)]
186. Wegiel, J.; Flory, M.; Kuchna, I.; Nowicki, K.; Ma, S.Y.; Imaki, H.; Wegiel, J.; Cohen, I.L.; London, E.; Wisniewski, T.; et al. Stereological study of the neuronal number and volume of 38 brain subdivisions of subjects diagnosed with autism reveals significant alterations restricted to the striatum, amygdala and cerebellum. *Acta Neuropathol. Commun.* **2014**, *2*, 141. [[CrossRef](#)] [[PubMed](#)]
187. Morgan, J.T.; Barger, N.; Amaral, D.G.; Schumann, C.M. Stereological study of amygdala glial populations in adolescents and adults with autism spectrum disorder. *PLoS ONE* **2014**, *9*, e110356. [[CrossRef](#)] [[PubMed](#)]

188. Boyle, M.P.; Bernard, A.; Thompson, C.L.; Ng, L.; Boe, A.; Mortrud, M.; Hawrylycz, M.J.; Jones, A.R.; Hevner, R.F.; Lein, E.S. Cell-type-specific consequences of reelin deficiency in the mouse neocortex, hippocampus, and amygdala. *J. Comp. Neurol.* **2011**, *519*, 2061–2089. [[CrossRef](#)] [[PubMed](#)]
189. Fatemi, S.H.; Aldinger, K.A.; Ashwood, P.; Bauman, M.L.; Blaha, C.D.; Blatt, G.J.; Chauhan, A.; Chauhan, V.; Dager, S.R.; Dickson, P.E.; et al. Consensus paper: Pathological role of the cerebellum in autism. *Cerebellum* **2012**, *11*, 777–807. [[CrossRef](#)] [[PubMed](#)]
190. D’Mello, A.M.; Crocetti, D.; Mostofsky, S.H.; Stoodley, C.J. Cerebellar gray matter and lobular volumes correlate with core autism symptoms. *Neuroimage Clin.* **2015**, *7*, 631–639. [[CrossRef](#)]
191. Hampson, D.R.; Blatt, G.J. Autism spectrum disorders and neuropathology of the cerebellum. *Front. Neurosci.* **2015**, *9*, 420. [[CrossRef](#)] [[PubMed](#)]
192. Skefos, J.; Cummings, C.; Enzer, K.; Holiday, J.; Weed, K.; Levy, E.; Yuce, T.; Kemper, T.; Bauman, M. Regional alterations in purkinje cell density in patients with autism. *PLoS ONE* **2014**, *9*, e81255. [[CrossRef](#)]
193. Fatemi, S.H.; Halt, A.R.; Realmuto, G.; Earle, J.; Kist, D.A.; Thuras, P.; Merz, A. Purkinje cell size is reduced in cerebellum of patients with autism. *Cell. Mol. Neurobiol.* **2002**, *22*, 171–175. [[CrossRef](#)]
194. Wegiel, J.; Kuchna, I.; Nowicki, K.; Imaki, H.; Wegiel, J.; Ma, S.Y.; Azmitia, E.C.; Banerjee, P.; Flory, M.; Cohen, I.L.; et al. Contribution of olivofloccular circuitry developmental defects to atypical gaze in autism. *Brain Res.* **2013**, *1512*, 106–122. [[CrossRef](#)]
195. Whitney, E.R.; Kemper, T.L.; Rosene, D.L.; Bauman, M.L.; Blatt, G.J. Density of cerebellar basket and stellate cells in autism: Evidence for a late developmental loss of Purkinje cells. *J. Neurosci. Res.* **2009**, *87*, 2245–2254. [[CrossRef](#)]
196. Maloku, E.; Covelo, I.R.; Hanbauer, I.; Guidotti, A.; Kadriu, B.; Hu, Q.; Davis, J.M.; Costa, E. Lower number of cerebellar Purkinje neurons in psychosis is associated with reduced reelin expression. *Proc. Natl. Acad. Sci. USA* **2010**, *107*, 4407–4411. [[CrossRef](#)] [[PubMed](#)]
197. Magliaro, C.; Cocito, C.; Bagatella, S.; Merighi, A.; Ahluwalia, A.; Lossi, L. The number of Purkinje neurons and their topology in the cerebellar vermis of normal and reln haplodeficient mouse. *Ann. Anat.* **2016**, *207*, 68–75. [[CrossRef](#)] [[PubMed](#)]
198. Keller, R.; Basta, R.; Salerno, L.; Elia, M. Autism, epilepsy, and synaptopathies: A not rare association. *Neurol. Sci.* **2017**, *38*, 1353–1361. [[CrossRef](#)] [[PubMed](#)]
199. Mercati, O.; Huguet, G.; Danckaert, A.; André-Leroux, G.; Maruani, A.; Bellinzoni, M.; Rolland, T.; Gouder, L.; Mathieu, A.; Buratti, J.; et al. CNTN6 mutations are risk factors for abnormal auditory sensory perception in autism spectrum disorders. *Mol. Psychiatry* **2016**, *22*, 625–633. [[CrossRef](#)] [[PubMed](#)]
200. Castagna, C.; Merighi, A.; Lossi, L. Decreased expression of synaptophysin 1 (SYP1 major synaptic vesicle protein p38) and contactin 6 (CNTN6/NB3) in the cerebellar vermis of reln haplodeficient mice. *Cell. Mol. Neurobiol.* **2019**, *39*, 833–856. [[CrossRef](#)] [[PubMed](#)]
201. Sundberg, M.; Tochitsky, I.; Buchholz, D.E.; Winden, K.; Kujala, V.; Kapur, K.; Cataltepe, D.; Turner, D.; Han, M.J.; Woolf, C.J.; et al. Purkinje cells derived from TSC patients display hypoexcitability and synaptic deficits associated with reduced FMRP levels and reversed by rapamycin. *Mol. Psychiatry* **2018**, *23*, 2167–2183. [[CrossRef](#)]
202. Tassano, E.; Uccella, S.; Giacomini, T.; Severino, M.; Fiorio, P.; Gimelli, G.; Ronchetto, P. Clinical and molecular characterization of two patients with CNTN6 copy number variations. *Cytogenet. Genome Res.* **2018**, *156*, 144–149. [[CrossRef](#)]
203. Garcia-Ortiz, J.E.; Zarazúa-Niño, A.I.; Hernández-Orozco, A.A.; Reyes-Oliva, E.A.; Pérez-Ávila, C.E.; Becerra-Solano, L.E.; Galán-Huerta, K.A.; Rivas-Estilla, A.M.; Córdova-Fletes, C. Case Report: Whole exome sequencing unveils an inherited truncating variant in CNTN6 (p. Ser189Ter) in a mexican child with autism spectrum disorder. *J. Autism Dev. Disord.* **2019**. [[CrossRef](#)]
204. Hu, J.; Liao, J.; Sathanoori, M.; Kochmar, S.; Sebastian, J.; Yatsenko, S.A.; Surti, U. CNTN6 copy number variations in 14 patients: A possible candidate gene for neurodevelopmental and neuropsychiatric disorders. *J. Neurodev. Disord.* **2015**, *7*, 26. [[CrossRef](#)]
205. Stoodley, C.J.; Schmahmann, J.D. Evidence for topographic organization in the cerebellum of motor control versus cognitive and affective processing. *Cortex* **2010**, *46*, 831–844. [[CrossRef](#)]
206. Schmahmann, J.D.; Weilburg, J.B.; Sherman, J.C. The neuropsychiatry of the cerebellum—insights from the clinic. *Cerebellum* **2007**, *6*, 254–267. [[CrossRef](#)] [[PubMed](#)]

207. Catani, M.; Jones, D.K.; Daly, E.; Embiricos, N.; Deeley, Q.; Pugliese, L.; Curran, S.; Robertson, D.; Murphy, D.G. Altered cerebellar feedback projections in Asperger syndrome. *Neuroimage* **2008**, *41*, 1184–1191. [[CrossRef](#)] [[PubMed](#)]
208. Catani, M.; Dell'Acqua, F.; de Schotten, M.T. A revised limbic system model for memory, emotion and behaviour. *Neurosci. Biobehav. Rev.* **2013**, *37*, 1724–1737. [[CrossRef](#)] [[PubMed](#)]
209. Bauman, M.L. Microscopic neuroanatomic abnormalities in autism. *Pediatrics* **1991**, *87*, 791–796.
210. Stanfield, A.C.; McIntosh, A.M.; Spencer, M.D.; Philip, R.; Gaur, S.; Lawrie, S.M. Towards a neuroanatomy of autism: A systematic review and meta-analysis of structural magnetic resonance imaging studies. *Eur. Psychiatry* **2008**, *23*, 289–299. [[CrossRef](#)]
211. Limperopoulos, C.; Bassan, H.; Gauvreau, K.; Robertson, R.L., Jr.; Sullivan, N.R.; Benson, C.B.; Avery, L.; Stewart, J.; Soul, J.S.; Ringer, S.A.; et al. Does cerebellar injury in premature infants contribute to the high prevalence of long-term cognitive, learning, and behavioral disability in survivors? *Pediatrics* **2007**, *120*, 584–593. [[CrossRef](#)]
212. D'Mello, A.M.; Stoodley, C.J. Cerebro-cerebellar circuits in autism spectrum disorder. *Front. Neurosci.* **2015**, *9*, 408. [[CrossRef](#)]
213. Stoodley, C.J. Distinct regions of the cerebellum show gray matter decreases in autism, ADHD, and developmental dyslexia. *Front. Syst. Neurosci.* **2014**, *8*, 92. [[CrossRef](#)]
214. Insel, T.R. Rethinking schizophrenia. *Nature* **2010**, *468*, 187–193. [[CrossRef](#)]
215. Van, L.; Boot, E.; Bassett, A.S. Update on the 22q11.2 deletion syndrome and its relevance to schizophrenia. *Curr. Opin. Psychiatry* **2017**, *30*, 191–196. [[CrossRef](#)]
216. Ishii, K.; Kubo, K.I.; Nakajima, K. Reelin and Neuropsychiatric Disorders. *Front. Cell. Neurosci.* **2016**, *10*, 229. [[CrossRef](#)] [[PubMed](#)]
217. Luo, X.; Chen, S.; Xue, L.; Chen, J.H.; Shi, Y.W.; Zhao, H. SNP variation of RELN gene and schizophrenia in a chinese population: A hospital-based case-control study. *Front. Genet.* **2019**, *10*, 175. [[CrossRef](#)] [[PubMed](#)]
218. Tost, H.; Weinberger, D.R. RELN rs7341475 and schizophrenia risk: Confusing, yet somehow intriguing. *Biol. Psychiatry* **2011**, *69*, e19. [[CrossRef](#)] [[PubMed](#)]
219. Weinberger, D.R. Future of Days Past: Neurodevelopment and Schizophrenia. *Schizophr. Bull.* **2017**, *43*, 1164–1168. [[CrossRef](#)]
220. Dietsche, B.; Kircher, T.; Falkenberg, I. Structural brain changes in schizophrenia at different stages of the illness: A selective review of longitudinal magnetic resonance imaging studies. *Aust. N. Z. J. Psychiatry* **2017**, *51*, 500–508. [[CrossRef](#)]
221. Kahn, R.S.; Sommer, I.E.; Murray, R.M.; Meyer-Lindenberg, A.; Weinberger, D.R.; Cannon, T.D.; O'Donovan, M.; Correll, C.U.; Kane, J.M.; Van Os, J.; et al. Schizophrenia. *Nat. Rev. Dis. Primers* **2015**, *1*, 15067. [[CrossRef](#)]
222. Bakhshi, K.; Chance, S.A. The neuropathology of schizophrenia: A selective review of past studies and emerging themes in brain structure and cytoarchitecture. *Neuroscience* **2015**, *303*, 82–102. [[CrossRef](#)]
223. Hoistad, M.; Heinsen, H.; Wicinski, B.; Schmitz, C.; Hof, P.R. Stereological assessment of the dorsal anterior cingulate cortex in schizophrenia: Absence of changes in neuronal and glial densities. *Neuropathol. Appl. Neurobiol.* **2013**, *39*, 348–361. [[CrossRef](#)]
224. Guidotti, A.; Auta, J.; Davis, J.M.; Di-Giorgi-Gerevini, V.; Dwivedi, Y.; Grayson, D.R.; Impagnatiello, F.; Pandey, G.; Pesold, C.; Sharma, R.; et al. Decrease in reelin and glutamic acid decarboxylase67 (GAD67) expression in schizophrenia and bipolar disorder: A postmortem brain study. *Arch. Gen. Psychiatry* **2000**, *57*, 1061–1069. [[CrossRef](#)]
225. Dienel, S.J.; Lewis, D.A. Alterations in cortical interneurons and cognitive function in schizophrenia. *Neurobiol. Dis.* **2019**, *131*, 104208. [[CrossRef](#)]
226. Curley, A.A.; Lewis, D.A. Cortical basket cell dysfunction in schizophrenia. *J. Physiol.* **2012**, *590*, 715–724. [[CrossRef](#)] [[PubMed](#)]
227. Lewis, D.A.; Curley, A.A.; Glausier, J.R.; Volk, D.W. Cortical parvalbumin interneurons and cognitive dysfunction in schizophrenia. *Trends Neurosci.* **2012**, *35*, 57–67. [[CrossRef](#)] [[PubMed](#)]
228. Ruzicka, W.B.; Zhubi, A.; Veldic, M.; Grayson, D.R.; Costa, E.; Guidotti, A. Selective epigenetic alteration of layer I GABAergic neurons isolated from prefrontal cortex of schizophrenia patients using laser-assisted microdissection. *Mol. Psychiatry* **2007**, *12*, 385–397. [[CrossRef](#)] [[PubMed](#)]
229. Lewis, D.A. The chandelier neuron in schizophrenia. *Dev. Neurobiol.* **2011**, *71*, 118–127. [[CrossRef](#)] [[PubMed](#)]

230. Glausier, J.R.; Lewis, D.A. Dendritic spine pathology in schizophrenia. *Neuroscience* **2013**, *251*, 90–107. [[CrossRef](#)]
231. MacDonald, M.L.; Alhassan, J.; Newman, J.T.; Richard, M.; Gu, H.; Kelly, R.M.; Sampson, A.R.; Fish, K.N.; Penzes, P.; Wills, Z.P.; et al. Selective loss of smaller spines in schizophrenia. *AJP* **2017**, *174*, 586–594. [[CrossRef](#)]
232. Matrisciano, F.; Tueting, P.; Dalal, I.; Kadriu, B.; Grayson, D.R.; Davis, J.M.; Nicoletti, F.; Guidotti, A. Epigenetic modifications of GABAergic interneurons are associated with the schizophrenia-like phenotype induced by prenatal stress in mice. *Neuropharmacology* **2013**, *68*, 184–194. [[CrossRef](#)]
233. Guidotti, A.; Grayson, D.R.; Caruncho, H.J. Epigenetic RELN dysfunction in schizophrenia and related neuropsychiatric disorders. *Front. Cell. Neurosci.* **2016**, *10*, 89. [[CrossRef](#)]
234. Gothelf, D.; Soreni, N.; Nachman, R.P.; Tyano, S.; Hiss, Y.; Reiner, O.; Weizman, A. Evidence for the involvement of the hippocampus in the pathophysiology of schizophrenia. *Eur. Neuropsychopharmacol.* **2000**, *10*, 389–395. [[CrossRef](#)]
235. Konradi, C.; Yang, C.K.; Zimmerman, E.I.; Lohmann, K.M.; Gresch, P.; Pantazopoulos, H.; Berretta, S.; Heckers, S. Hippocampal interneurons are abnormal in schizophrenia. *Schizophr. Res.* **2011**, *131*, 165–173. [[CrossRef](#)]
236. Mavroudis, I.A.; Petrides, F.; Manani, M.; Chatzinikolaou, F.; Ciobica, A.S.; Padurariu, M.; Kazis, D.; Njau, S.N.; Costa, V.G.; Baloyannis, S.J. Purkinje cells pathology in schizophrenia. A morphometric approach. *Rom. J. Morphol. Embryol.* **2017**, *58*, 419–424. [[PubMed](#)]
237. Eastwood, S.L.; Cotter, D.; Harrison, P.J. Cerebellar synaptic protein expression in schizophrenia. *Neuroscience* **2001**, *105*, 219–229. [[CrossRef](#)]
238. Bey, A.L.; Jiang, Y.H. Overview of mouse models of autism spectrum disorders. *Curr. Protoc. Pharmacol.* **2014**, *66*, 5–26. [[PubMed](#)]
239. Tueting, P.; Costa, E.; Dwivedi, Y.; Guidotti, A.; Impagnatiello, F.; Manev, R.; Pesold, C. The phenotypic characteristics of heterozygous reeler mouse. *Neuroreport* **1999**, *10*, 1329–1334. [[CrossRef](#)]
240. Brigman, J.L.; Padukiewicz, K.E.; Sutherland, M.L.; Rothblat, L.A. Executive functions in the heterozygous reeler mouse model of schizophrenia. *Behav. Neurosci.* **2006**, *120*, 984–988. [[CrossRef](#)]
241. Ognibene, E.; Adriani, W.; Macri, S.; Laviola, G. Neurobehavioural disorders in the infant reeler mouse model: Interaction of genetic vulnerability and consequences of maternal separation. *Behav. Brain Res.* **2007**, *177*, 142–149. [[CrossRef](#)]
242. Ognibene, E.; Adriani, W.; Granstrem, O.; Pieretti, S.; Laviola, G. Impulsivity–anxiety-related behavior and profiles of morphine-induced analgesia in heterozygous reeler mice. *Brain Res.* **2007**, *1131*, 173–180. [[CrossRef](#)]
243. Barr, A.M.; Fish, K.N.; Markou, A.; Honer, W.G. Heterozygous reeler mice exhibit alterations in sensorimotor gating but not presynaptic proteins. *Eur. J. Neurosci.* **2008**, *27*, 2568–2574. [[CrossRef](#)]
244. Salinger, W.L.; Ladrow, P.; Wheeler, C. Behavioral phenotype of the reeler mutant mouse: Effects of RELN gene dosage and social isolation. *Behav. Neurosci.* **2003**, *117*, 1257–1275. [[CrossRef](#)]
245. Podhorna, J.; Didriksen, M. The heterozygous reeler mouse: Behavioural phenotype. *Behav. Brain Res.* **2004**, *153*, 43–54. [[CrossRef](#)]
246. Krueger, D.D.; Howell, J.L.; Hebert, B.F.; Olausson, P.; Taylor, J.R.; Nairn, A.C. Assessment of cognitive function in the heterozygous reeler mouse. *Psychopharmacology* **2006**, *189*, 95–104. [[CrossRef](#)] [[PubMed](#)]
247. Michetti, C.; Romano, E.; Altabella, L.; Caruso, A.; Castelluccio, P.; Bedse, G.; Gaetani, S.; Canese, R.; Laviola, G.; Scattoni, M.L. Mapping pathological phenotypes in reelin mutant mice. *Front. Pediatr.* **2014**, *2*, 95. [[CrossRef](#)] [[PubMed](#)]
248. Teixeira, C.M.; Martín, E.D.; Sahún, I.; Masachs, N.; Pujadas, L.; Corvelo, A.; Bosch, C.; Rossi, D.; Martinez, A.; Maldonado, R.; et al. Overexpression of Reelin Prevents the Manifestation of Behavioral Phenotypes Related to Schizophrenia and Bipolar Disorder. *Neuropsychopharmacology* **2011**, *36*, 2395–2405. [[CrossRef](#)] [[PubMed](#)]
249. Romano, E.; Michetti, C.; Caruso, A.; Laviola, G.; Scattoni, M.L. Characterization of neonatal vocal and motor repertoire of reelin mutant mice. *PLoS ONE* **2013**, *8*, e64407. [[CrossRef](#)] [[PubMed](#)]
250. Ottman, R.; Risch, N.; Hauser, W.A.; Pedley, T.A.; Lee, J.H.; Barker-Cummings, C.; Lustenberger, A.; Nagle, K.J.; Lee, K.S.; Scheuer, M.L.; et al. Localization of a gene for partial epilepsy to chromosome 10q. *Nat. Genet.* **1995**, *10*, 56–60. [[CrossRef](#)] [[PubMed](#)]

251. Michelucci, R.; Pasini, E.; Nobile, C. Lateral temporal lobe epilepsies: Clinical and genetic features. *Epilepsia* **2009**, *50*, 52–54. [[CrossRef](#)] [[PubMed](#)]
252. Boycott, K.M.; Flavelle, S.; Bureau, A.; Glass, H.C.; Fujiwara, T.M.; Wirrell, E.; Davey, K.; Chudley, A.E.; Scott, J.N.; McLeod, D.R.; et al. Homozygous deletion of the very low density lipoprotein receptor gene causes autosomal recessive cerebellar hypoplasia with cerebral gyral simplification. *Am. J. Hum. Genet.* **2005**, *77*, 477–483. [[CrossRef](#)]
253. Garden, G. Spinocerebellar Ataxia Type 7. In *GeneReviews®*; Adam, M.P., Ardinger, H.H., Pagon, R.A., Wallace, S.E., Eds.; University of Washington: Seattle, WA, USA, 1993.
254. Lai, M.C.; Lombardo, M.V.; Baron-Cohen, S. Autism. *Lancet* **2014**, *383*, 896–910. [[CrossRef](#)]
255. Marino, M.J. The use and misuse of statistical methodologies in pharmacology research. *Biochem. Pharmacol.* **2014**, *87*, 78–92. [[CrossRef](#)]
256. Motulsky, H.J. Common misconceptions about data analysis and statistics. *Br. J. Pharmacol.* **2015**, *172*, 2126–2132. [[CrossRef](#)]



© 2019 by the authors. Licensee MDPI, Basel, Switzerland. This article is an open access article distributed under the terms and conditions of the Creative Commons Attribution (CC BY) license (<http://creativecommons.org/licenses/by/4.0/>).